



Radiology for TB Nurse Case Management

Megan Devine, MD

September 23, 2026

TB Nurse Case Management • September 23 – 25, 2026 • Edinburg, Texas



Megan Devine, MD

Has the following disclosures to make:

- No conflict of interests
- No relevant financial relationships with any commercial companies pertaining to this activity





Radiology for TB Nurse Case Management

Megan Devine, MD

Heartland TB Center

Associate Professor

Pulmonary and Critical Care Medicine

University of Texas Health Science Center at Tyler

Chest Radiology in TB

- X-Rays penetrate air, absorbed by fluids/solids
- Chest radiographs show us shadows of organs and structures in the chest
- Interpretation of a chest radiograph is pattern recognition that requires clinical correlation for true diagnosis
- To know what “abnormal” looks like, you have to know what “normal” looks like



Chest Radiology Basics

- Dark/black = Air
- Dense White = Calcium (Bone Density)
- White = Water Density (Everything else)
 - Water
 - Blood
 - Fat
 - Tissue
 - Pus



Posterior-Anterior CXR

Normal CXR- distance 6 feet from X ray tube to cassette
to reduce magnification and enhance sharpness.

Same Patient, Two Views

PA

AP

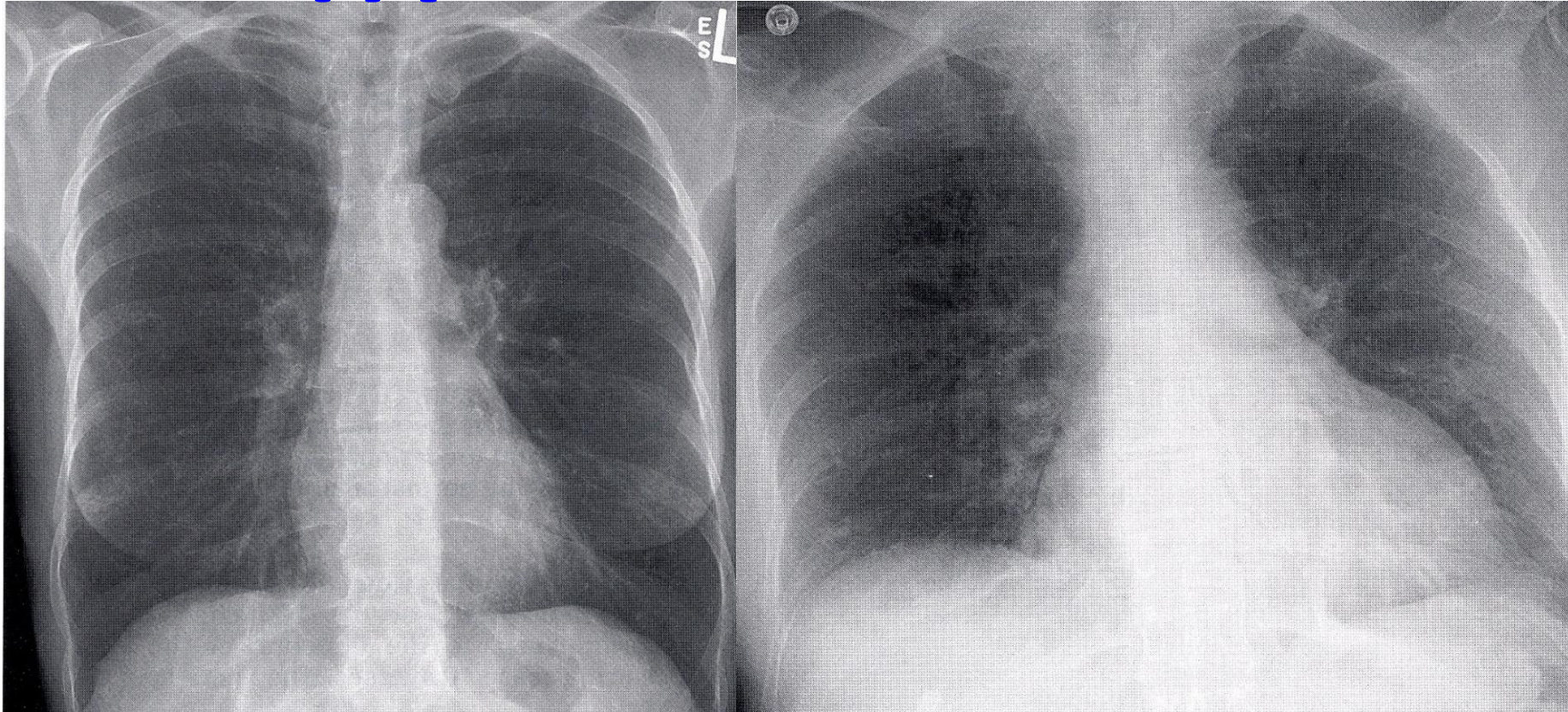

AP is taken at a shorter X-ray tube to receptor distance.
Compared with the PA CXR, the AP has a greater magnification, and the anatomy appears less sharp.





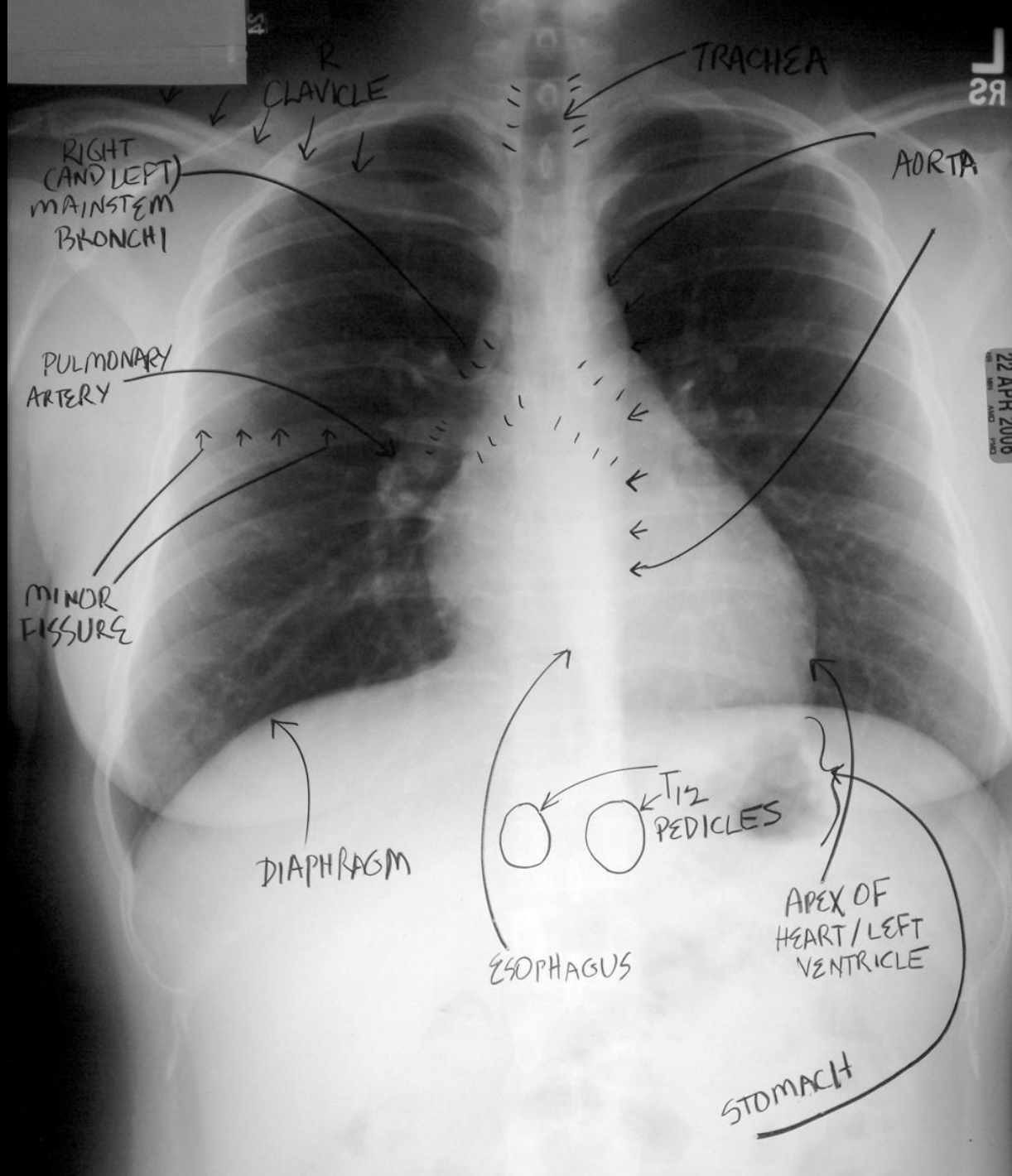

22 APR 2006



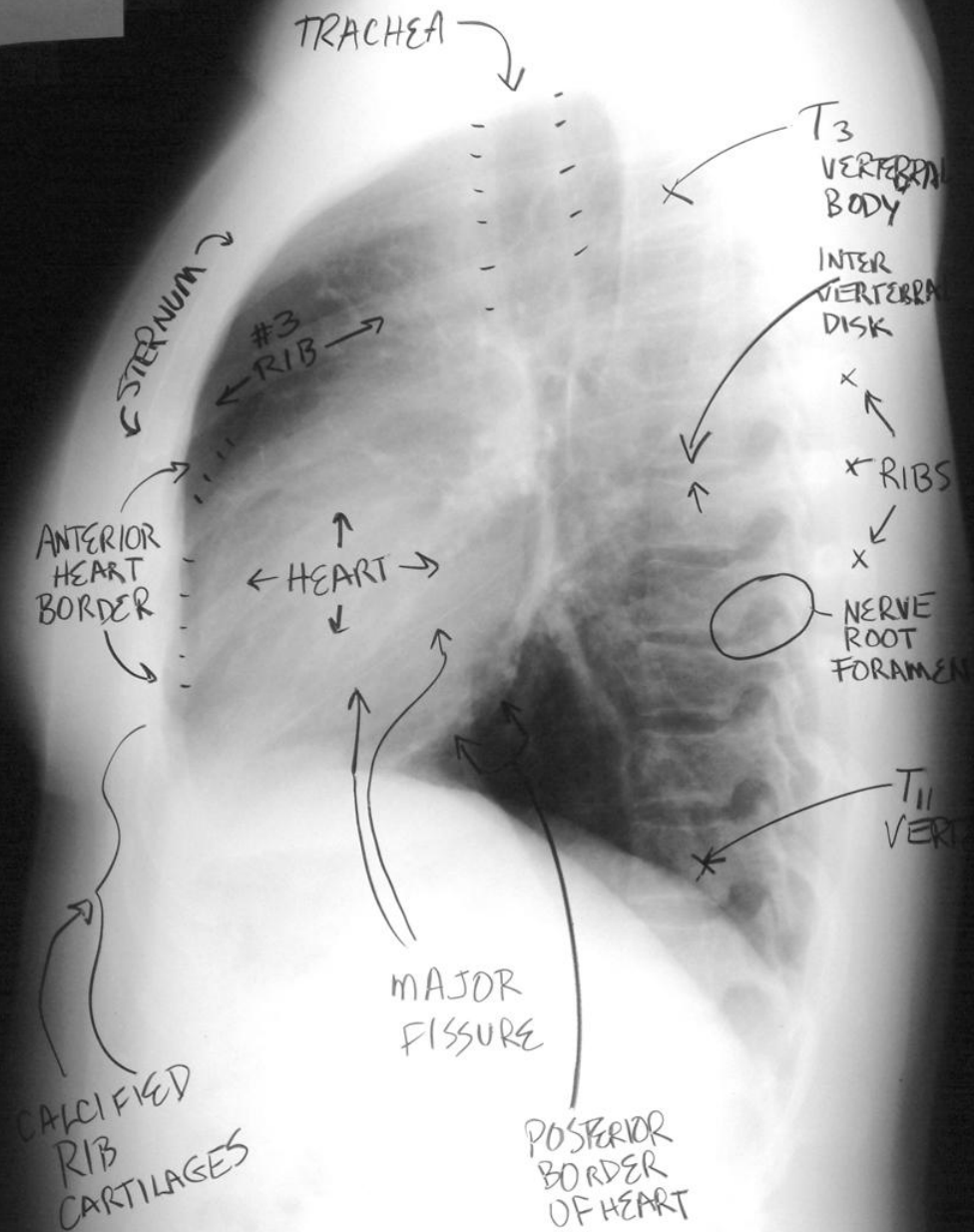

Role of CT in the Diagnosis of TB

- CT is not the primary radiologic diagnostic test for TB (CT is overused in the US)
- Usually don't need CT for cavitary consolidation
- If TB is a possible diagnosis, sputum for AFB should be obtained prior to CT
- In most instances, CT should be reserved for patients in whom the diagnosis is unclear

But...if a CT scan has been performed, we want to review it.
Please get the report and the images!

Common Radiographic Patterns



Cavitation



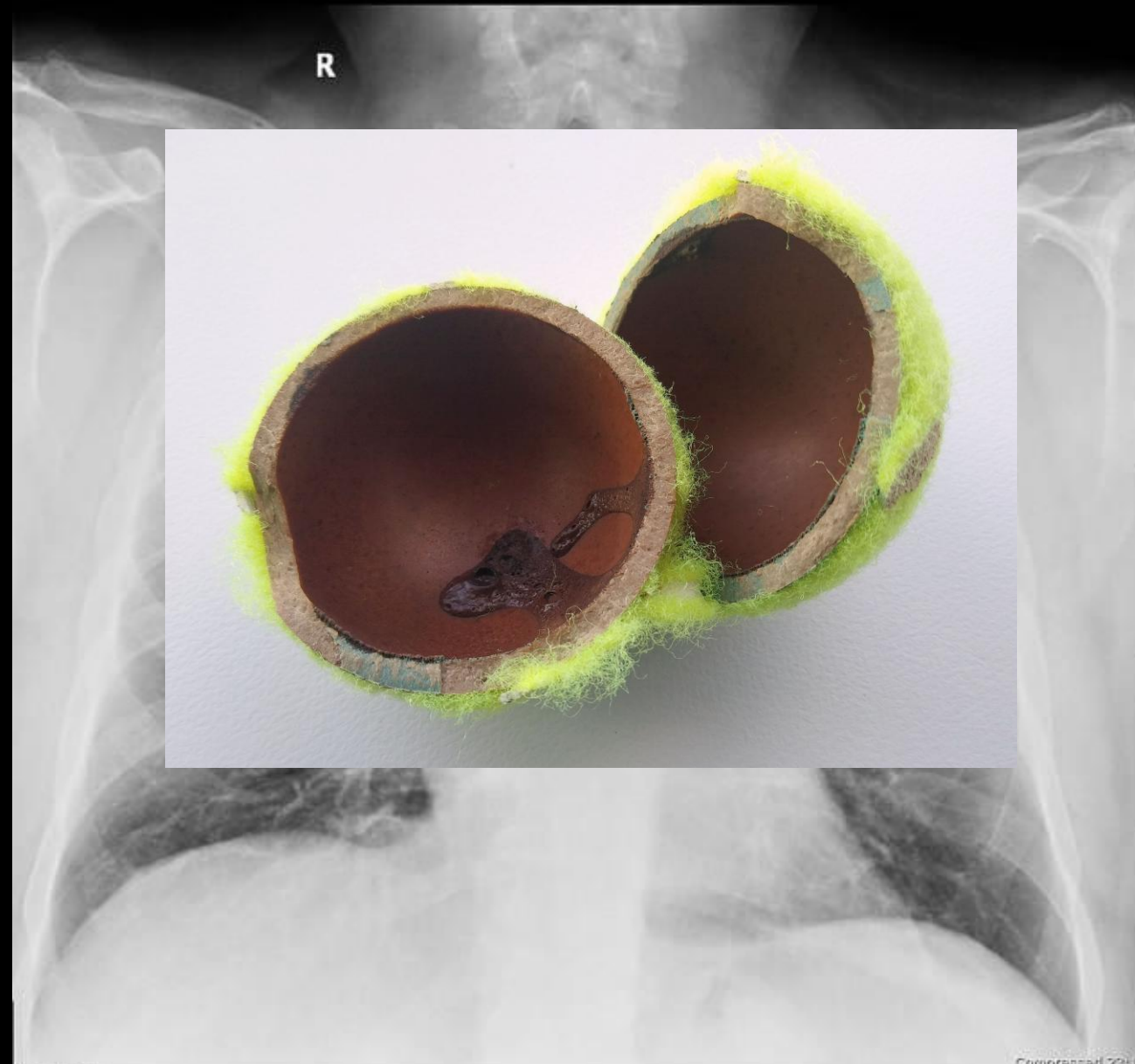

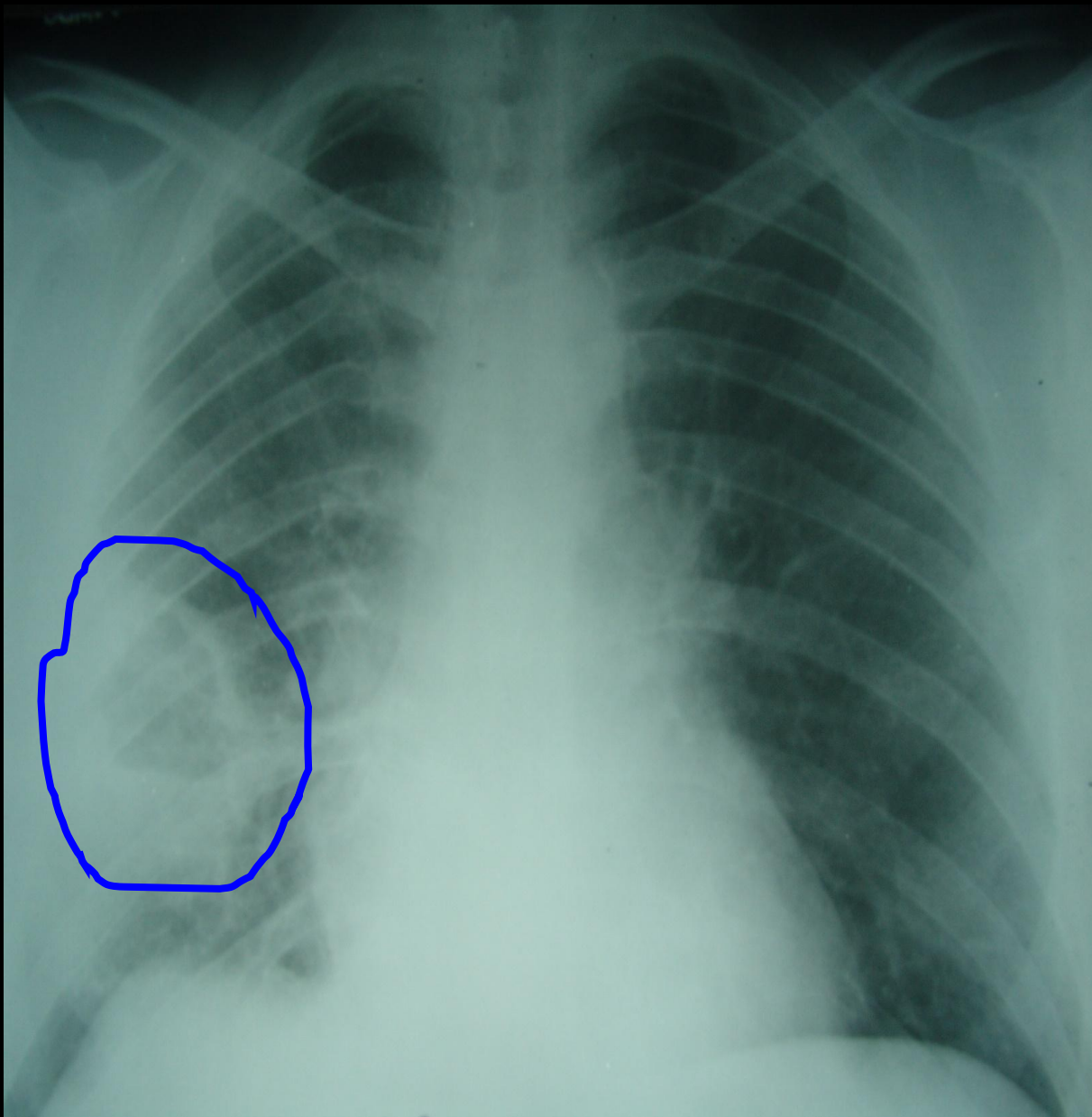

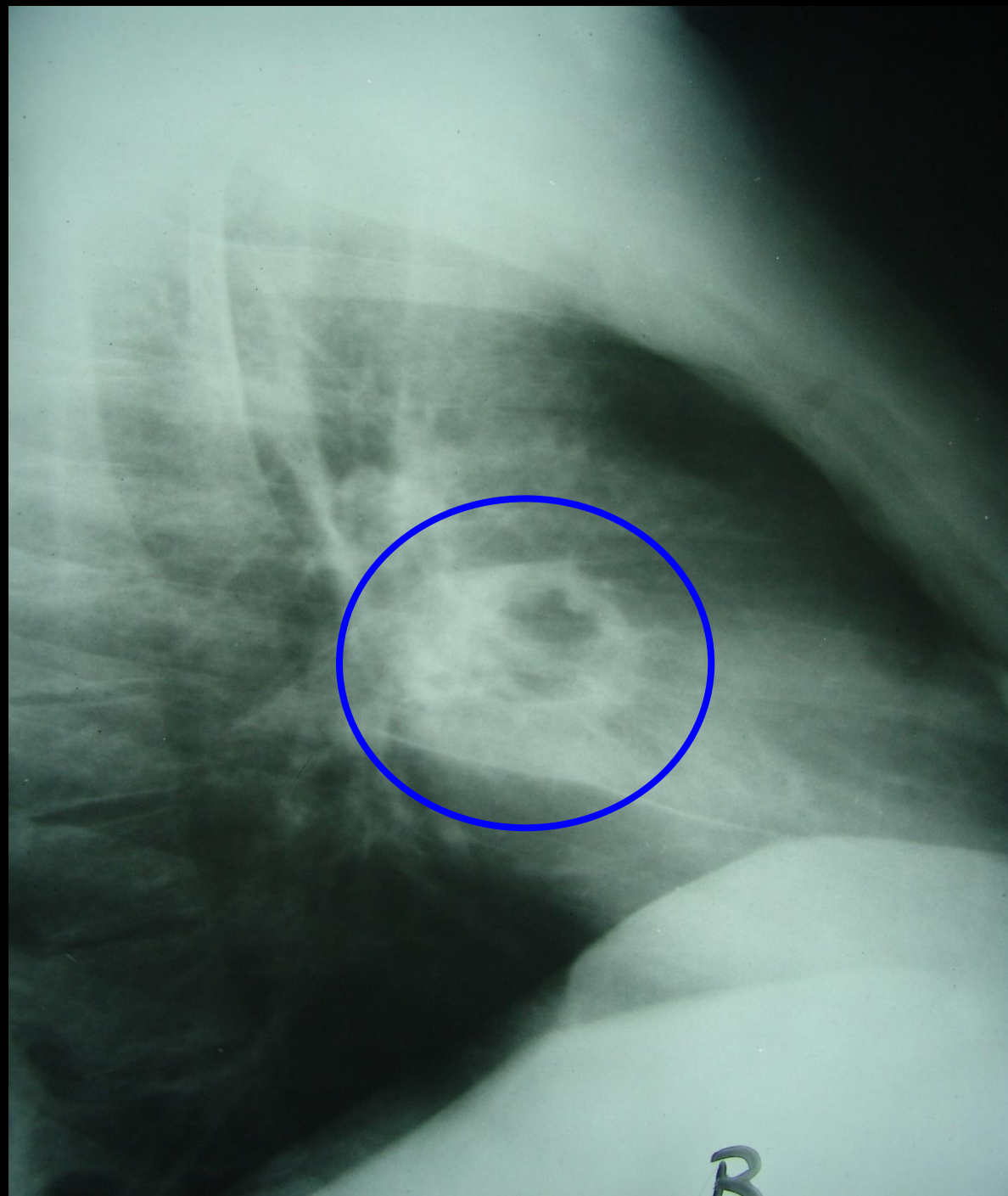

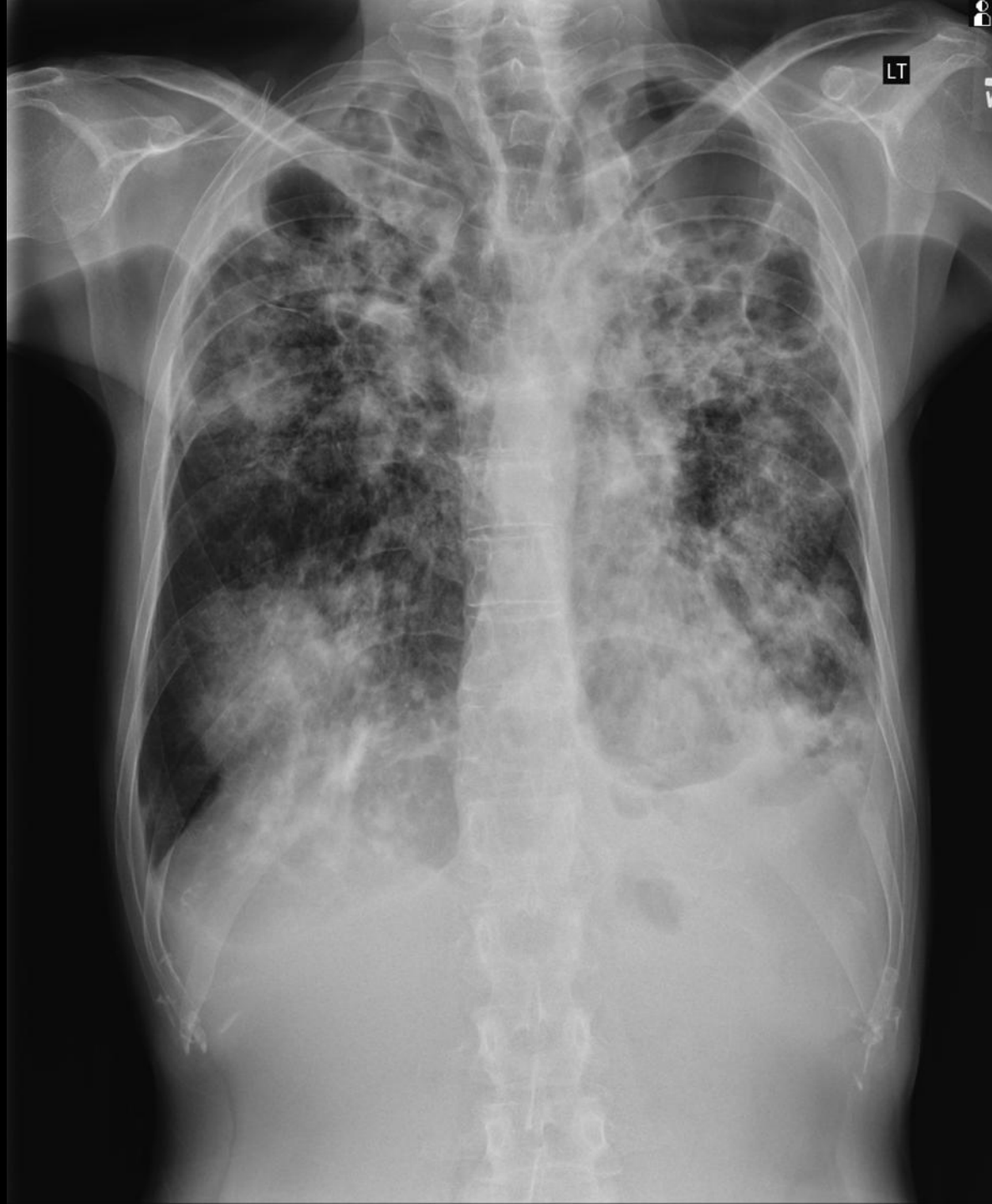

Nodules

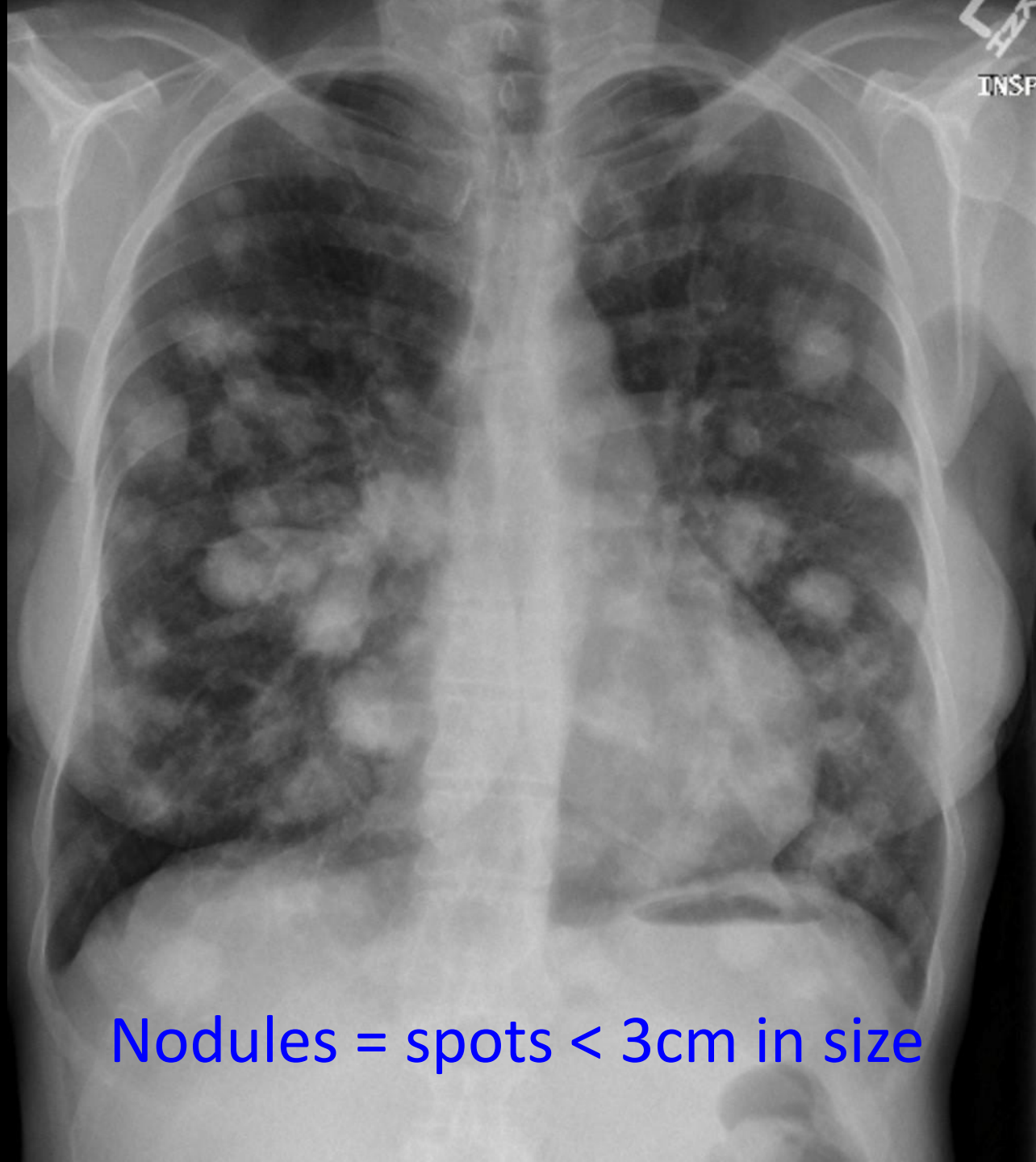

Nodules = spots < 3cm in size

Miliary Nodules

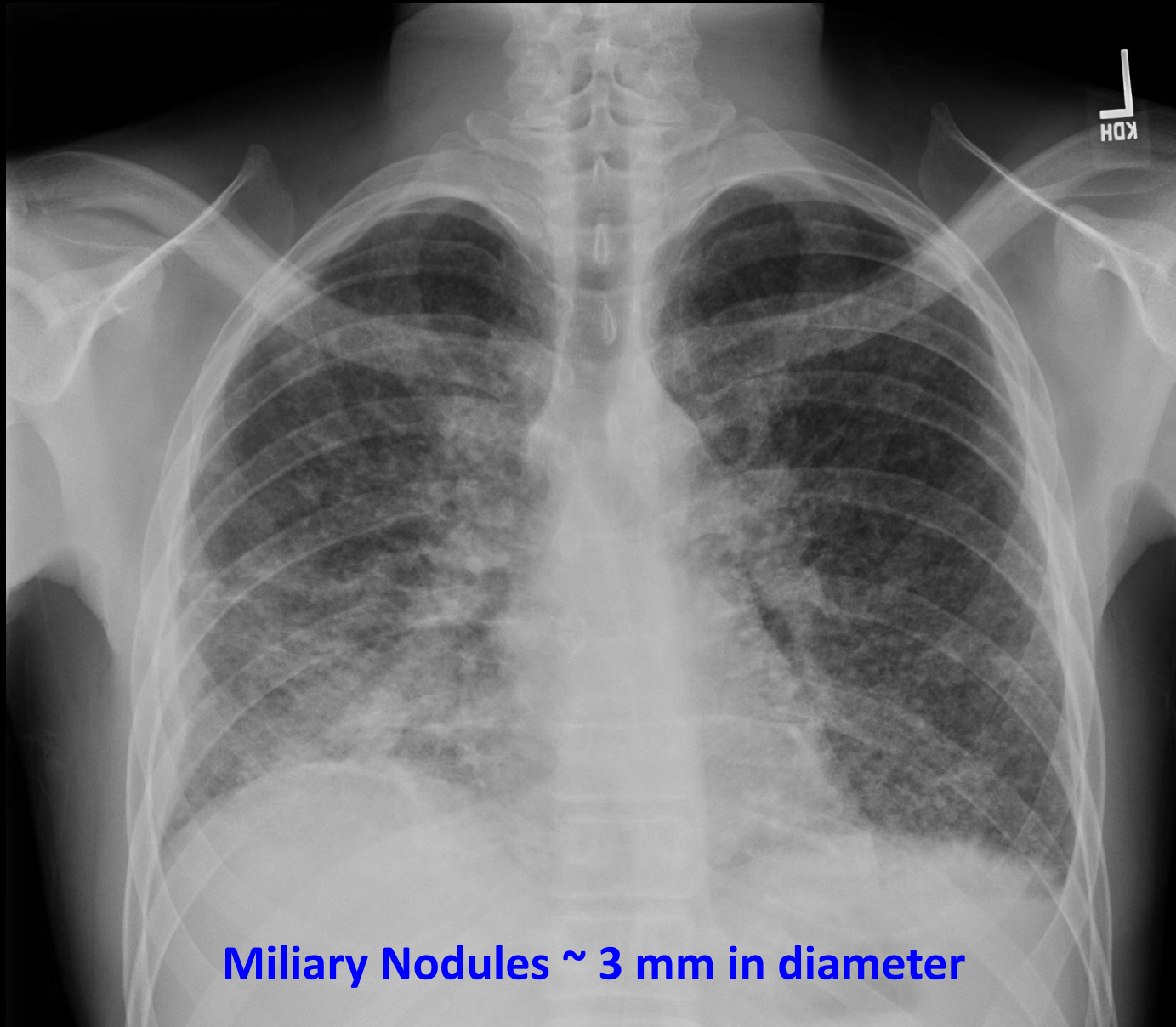

Miliary Nodules ~ 3 mm in diameter



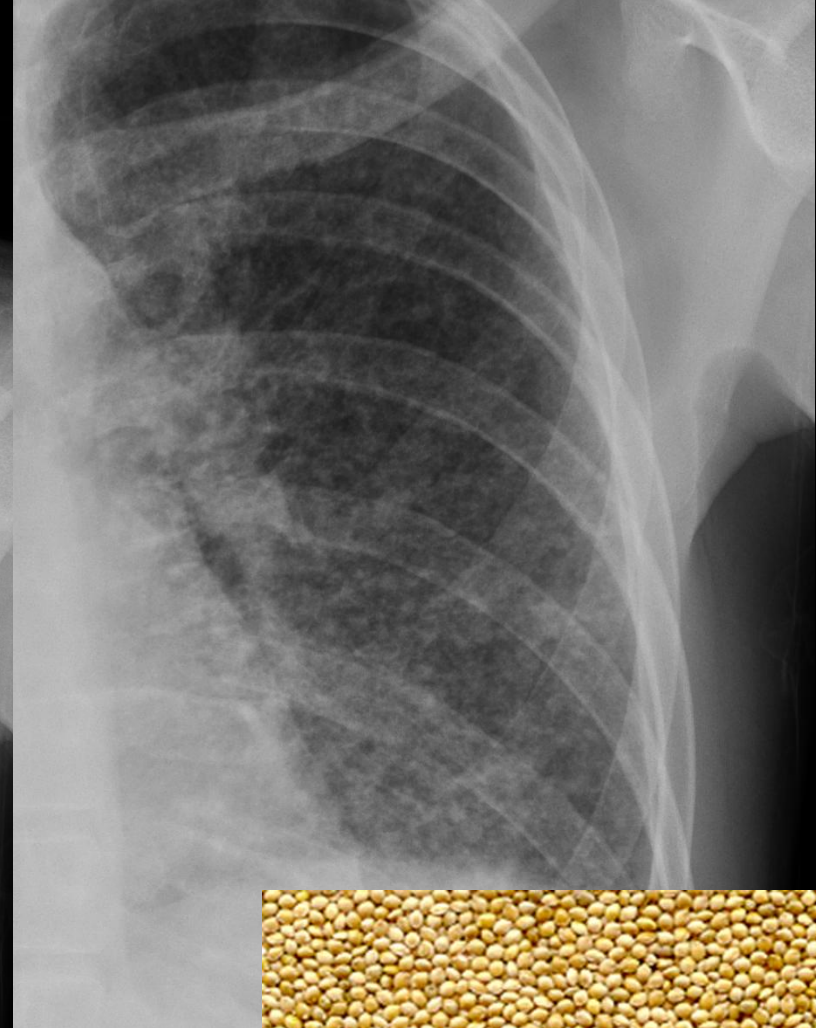

Miliary TB



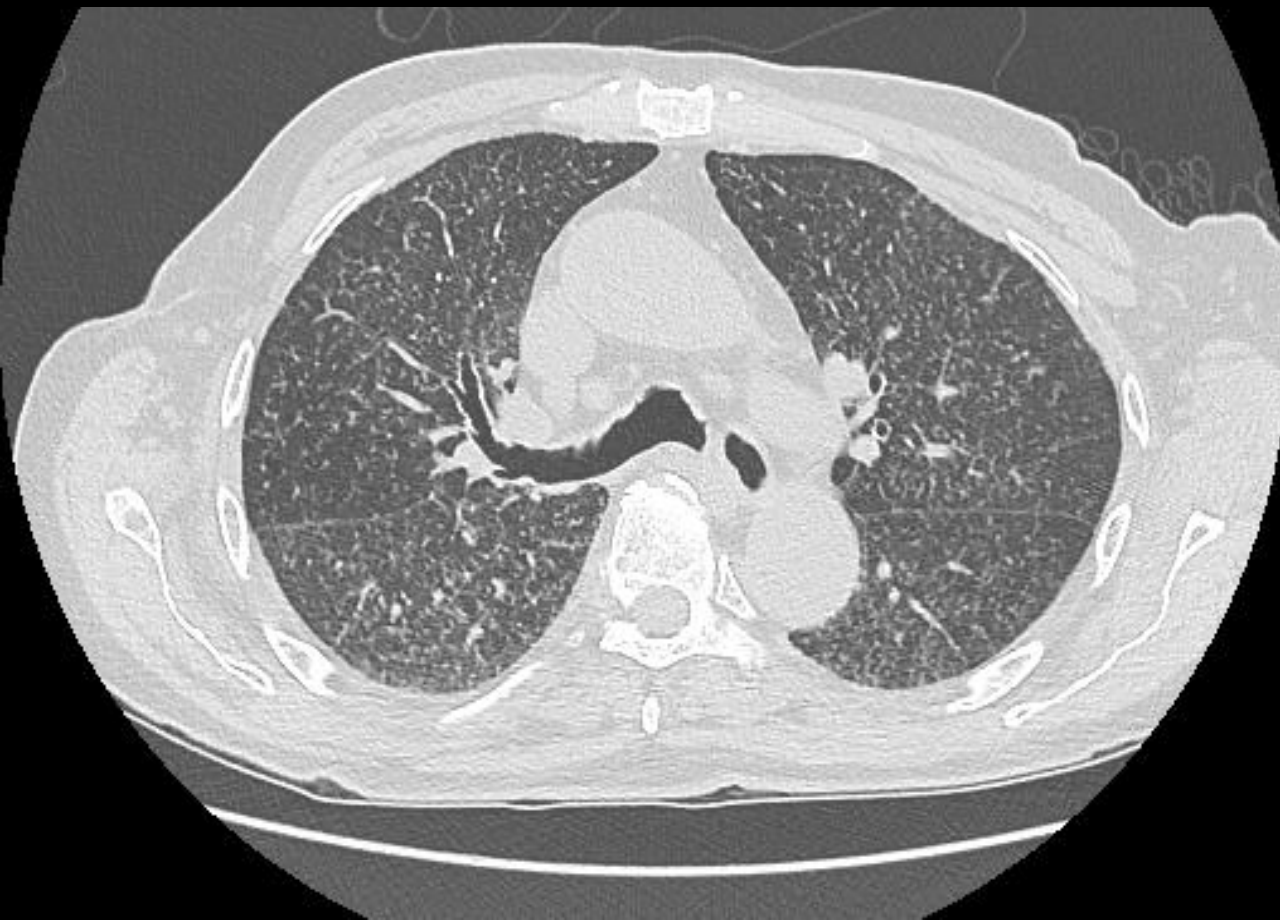

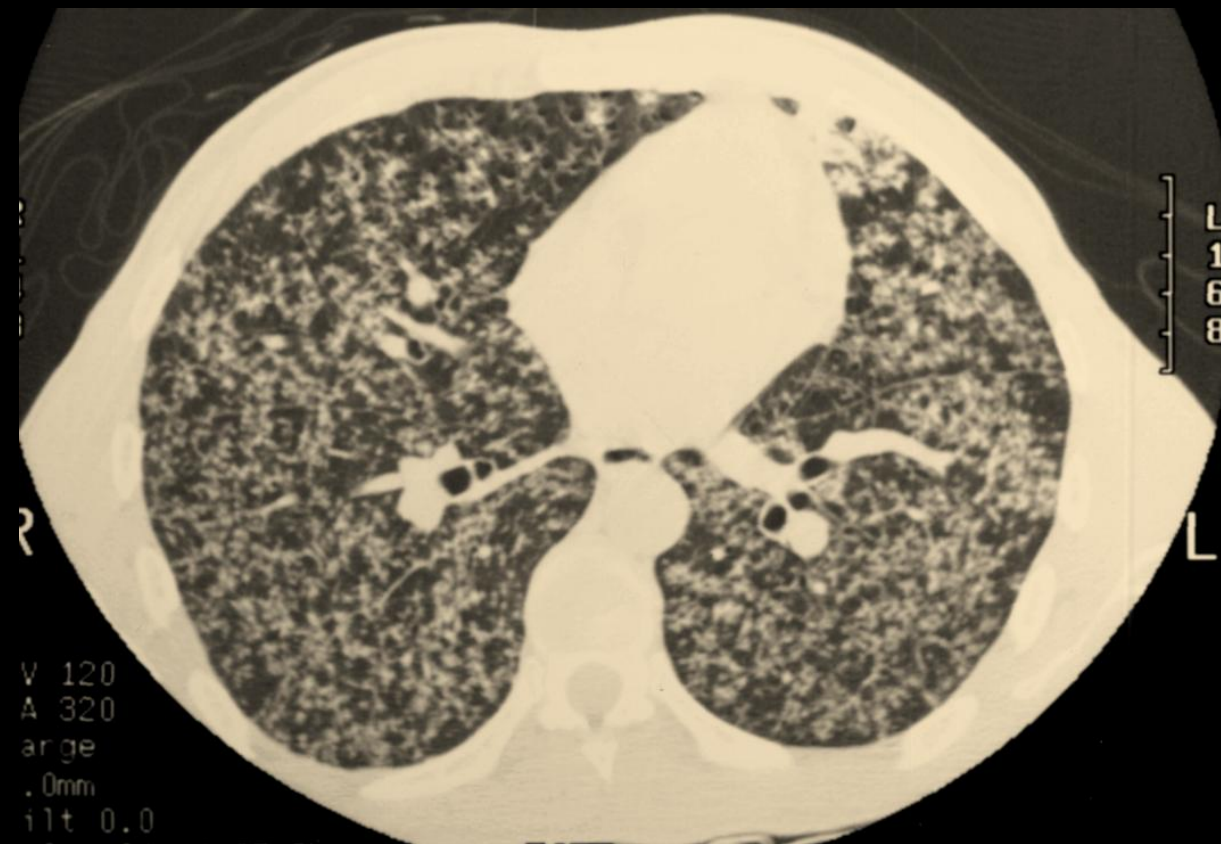

Tree in Bud Nodules





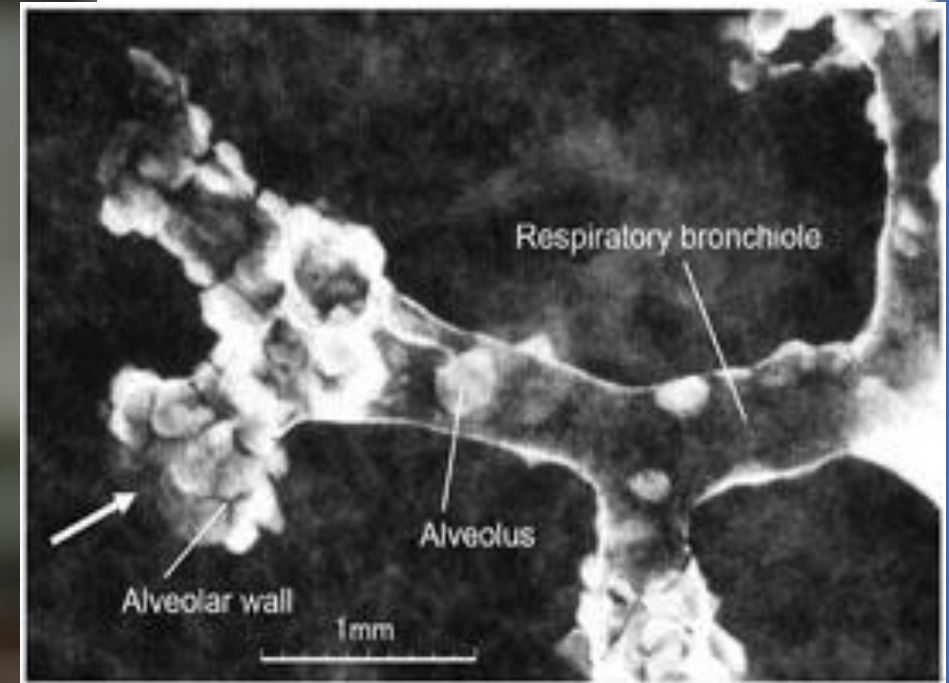

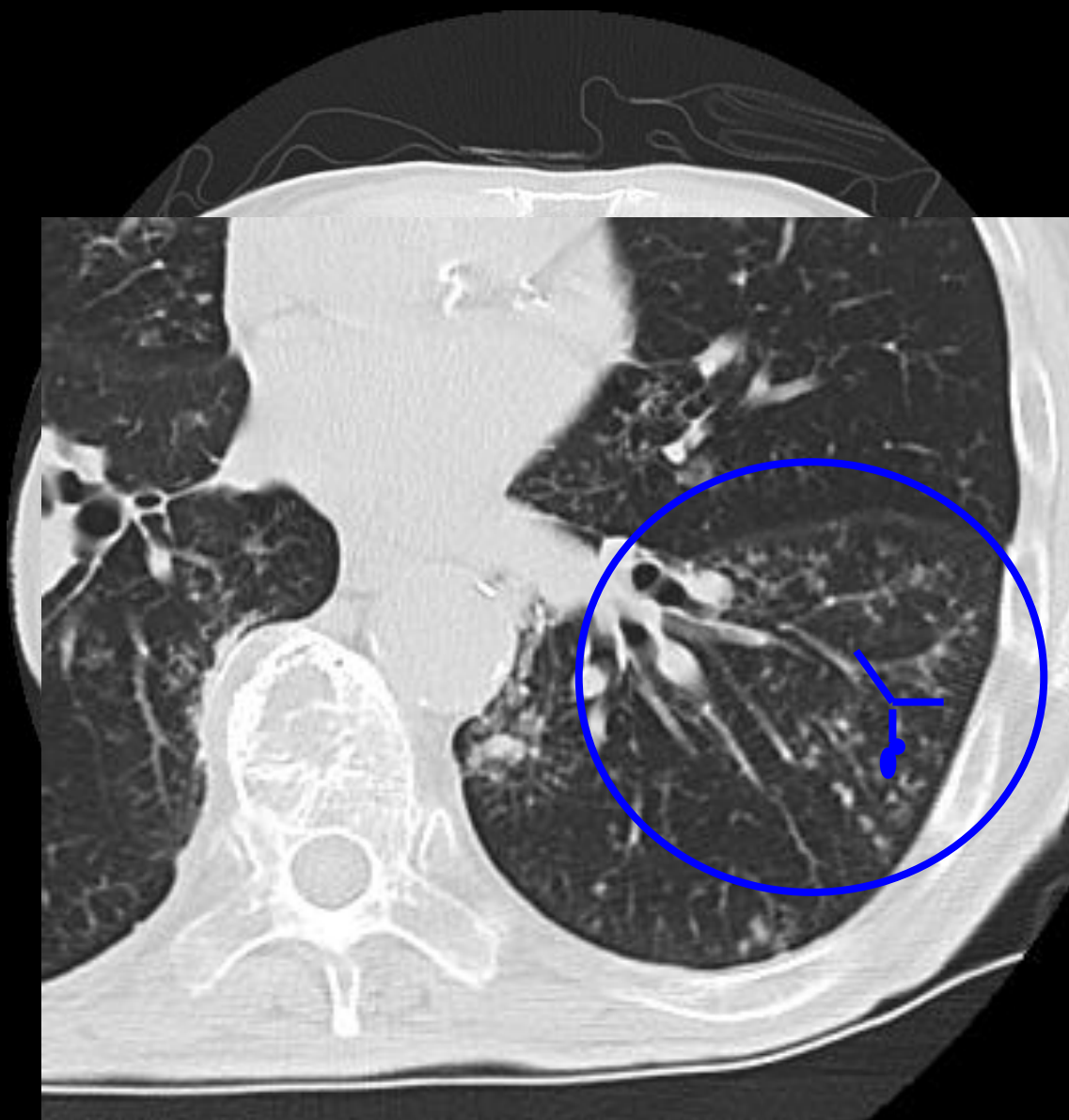

Adenopathy



Thoracic Lymphnodes

1 Low cervical, supraclavicular and sternal notch nodes

2R Upper Paratracheal (right)

2L Upper Paratracheal (left)

4R Lower Paratracheal (right)

4L Lower Paratracheal (left)

5 Subaortic

7 Subcarinal

8 Paraesophageal (below carina)

9 Pulmonary ligament

10 Hilar

11 Interlobar

12 Lobar





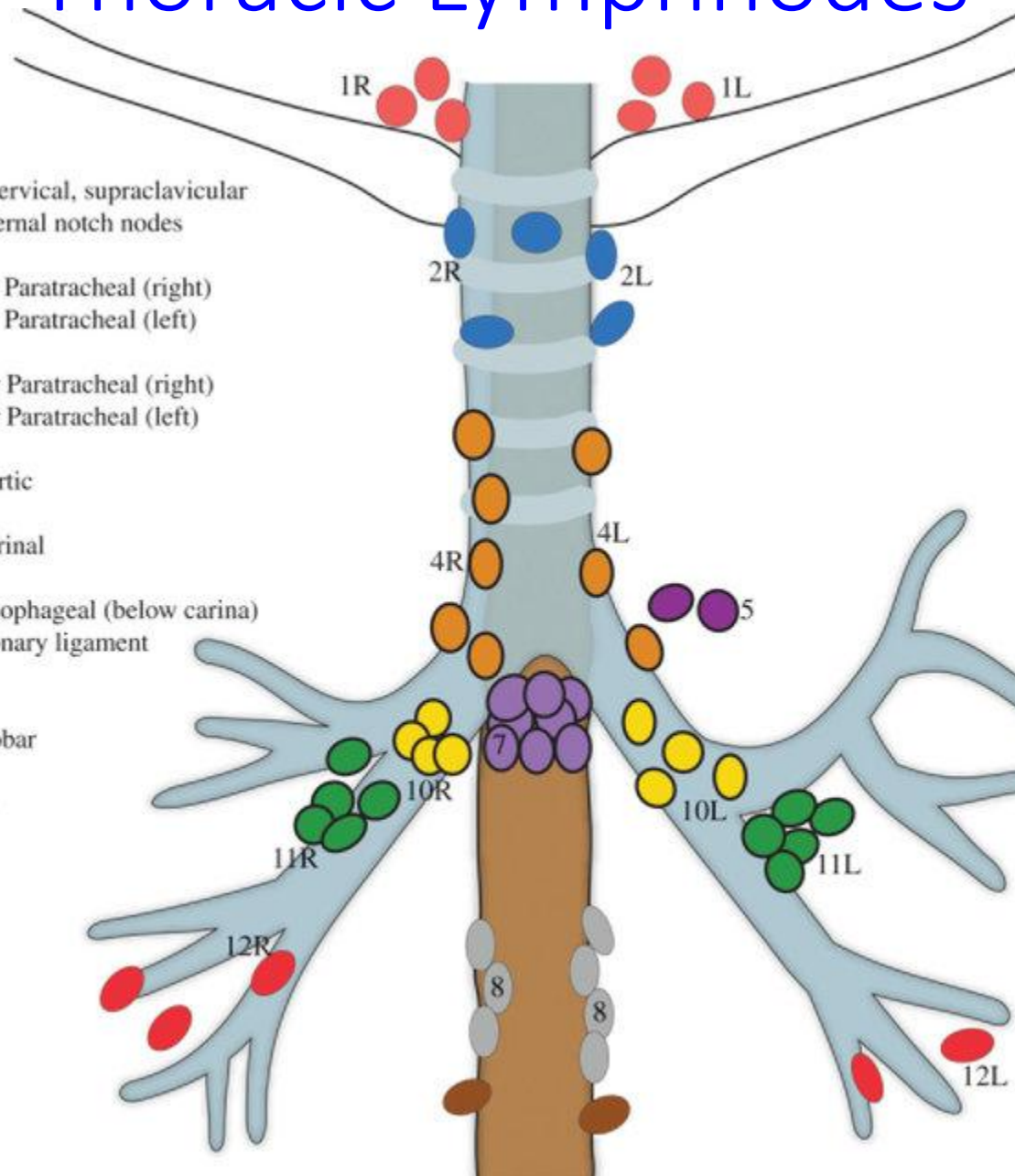

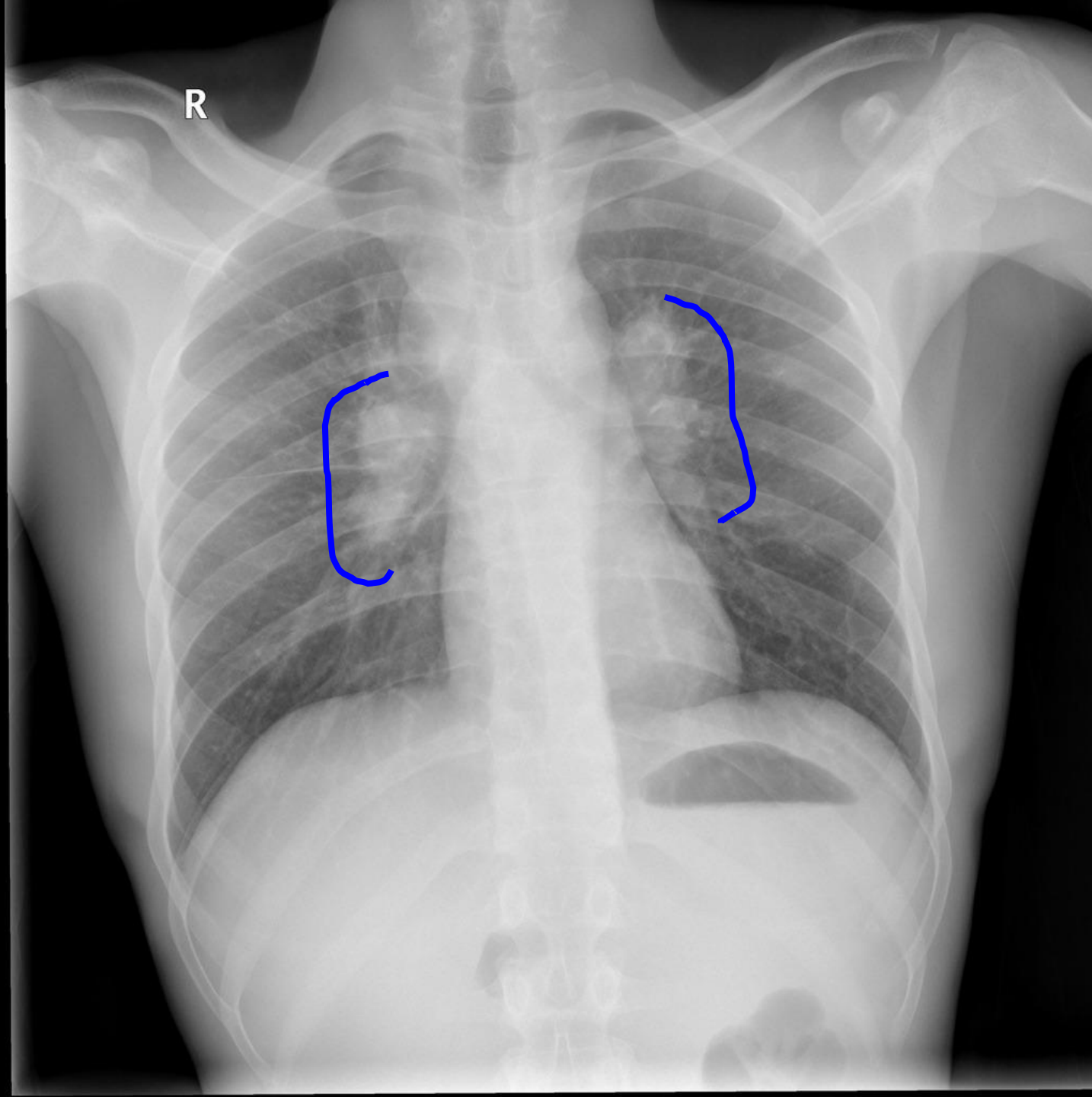

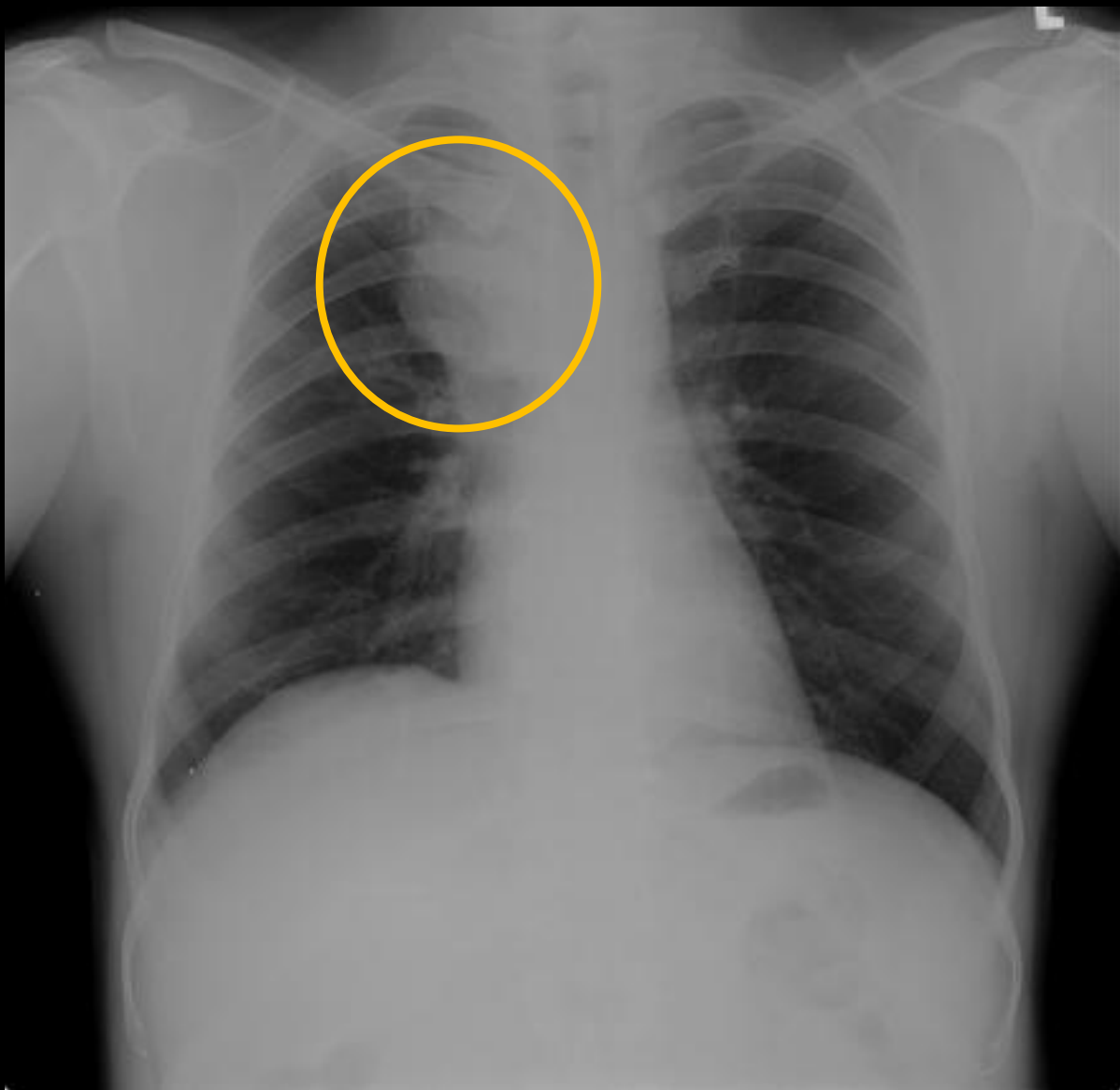

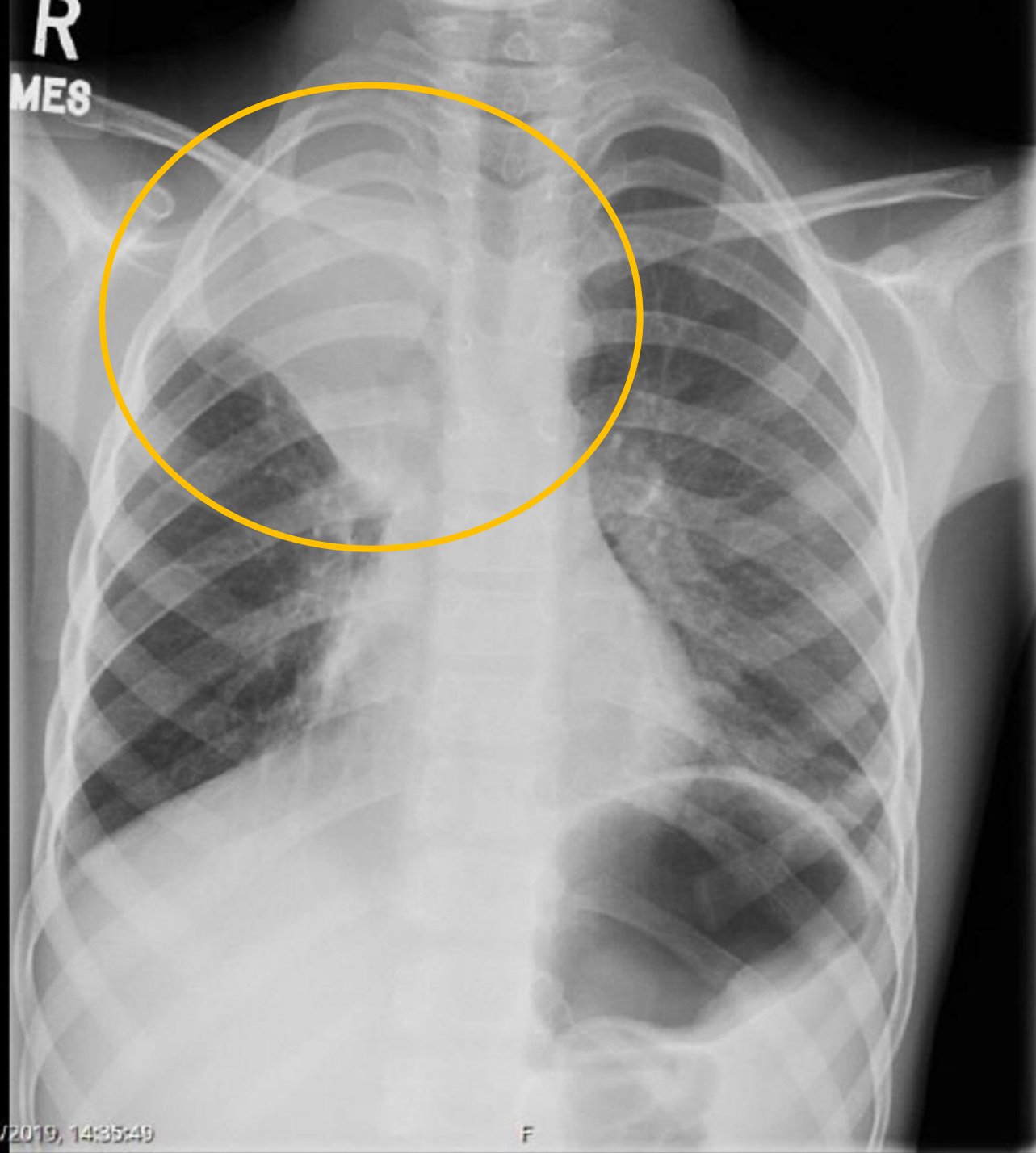

Consolidation



LUNG CONSOLIDATION

Lung consolidation is a condition in which normally air-filled lung tissue becomes filled with fluid, pus, blood, or other material, making it appear solid or "consolidated" on imaging studies like chest X-rays or CT scans.

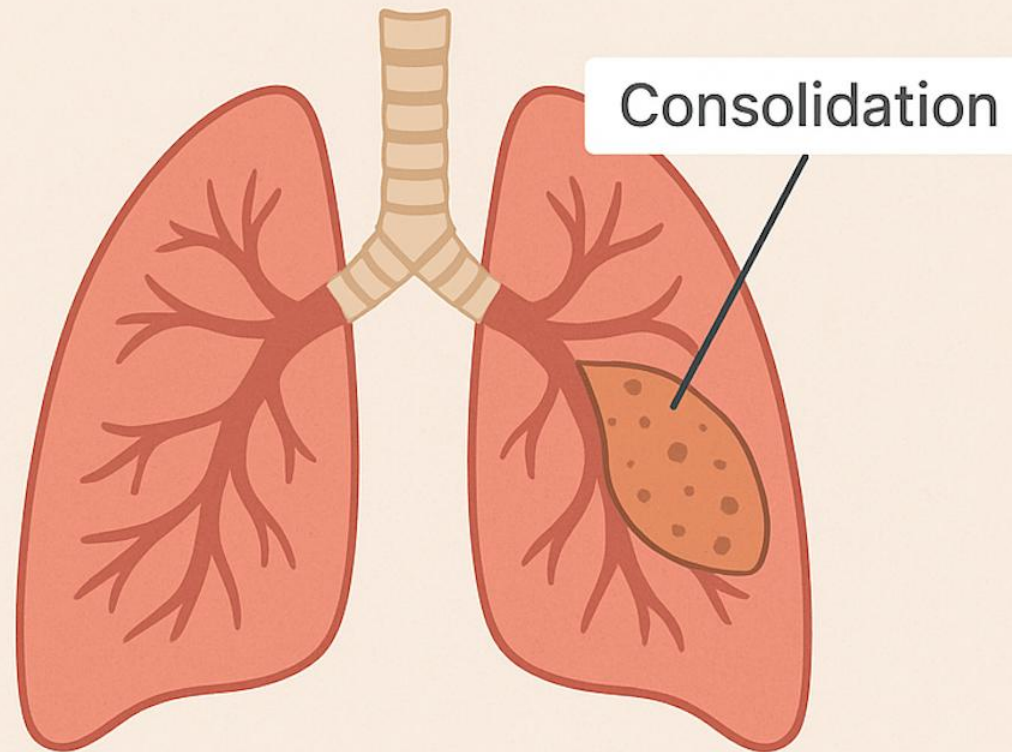

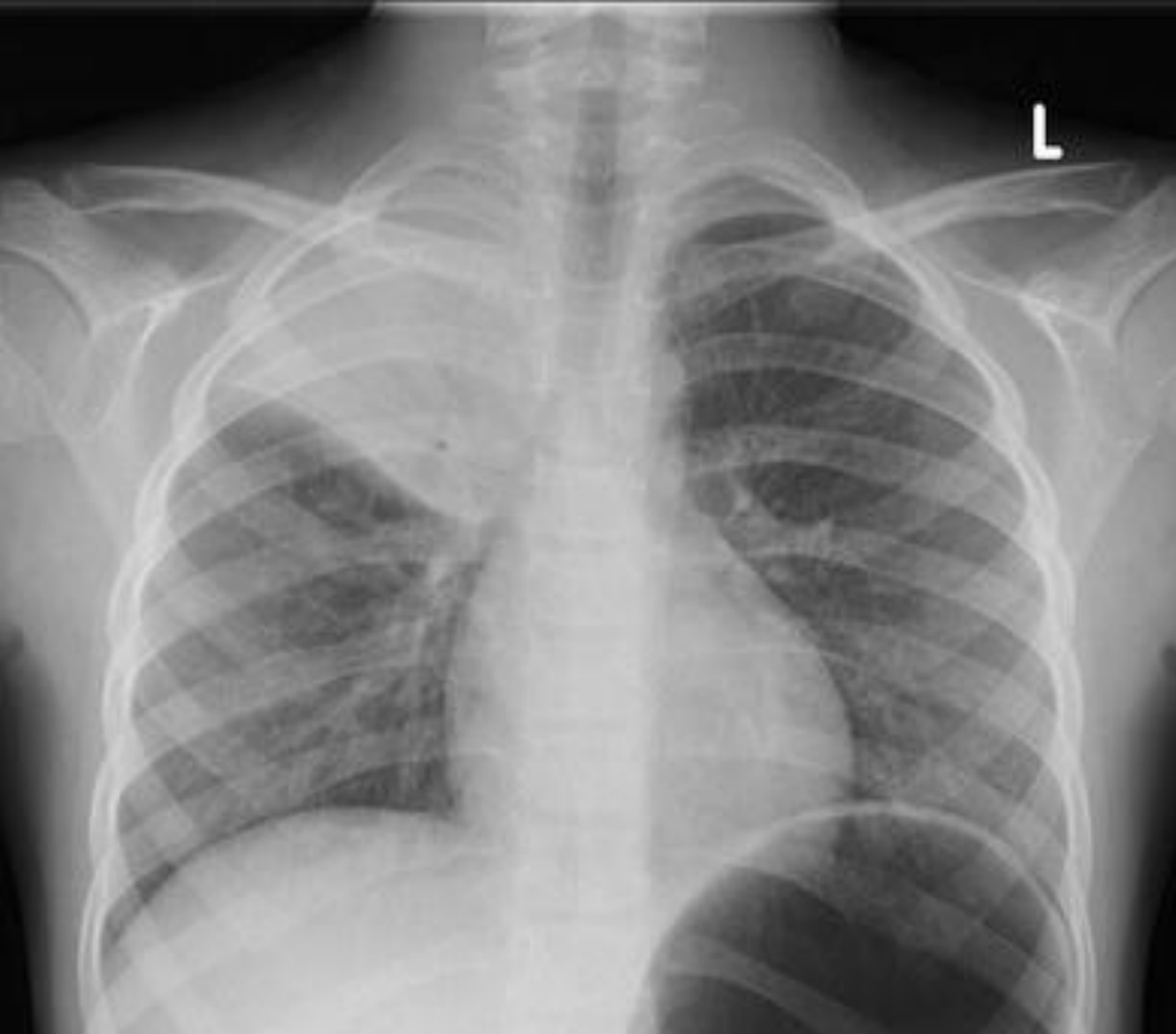

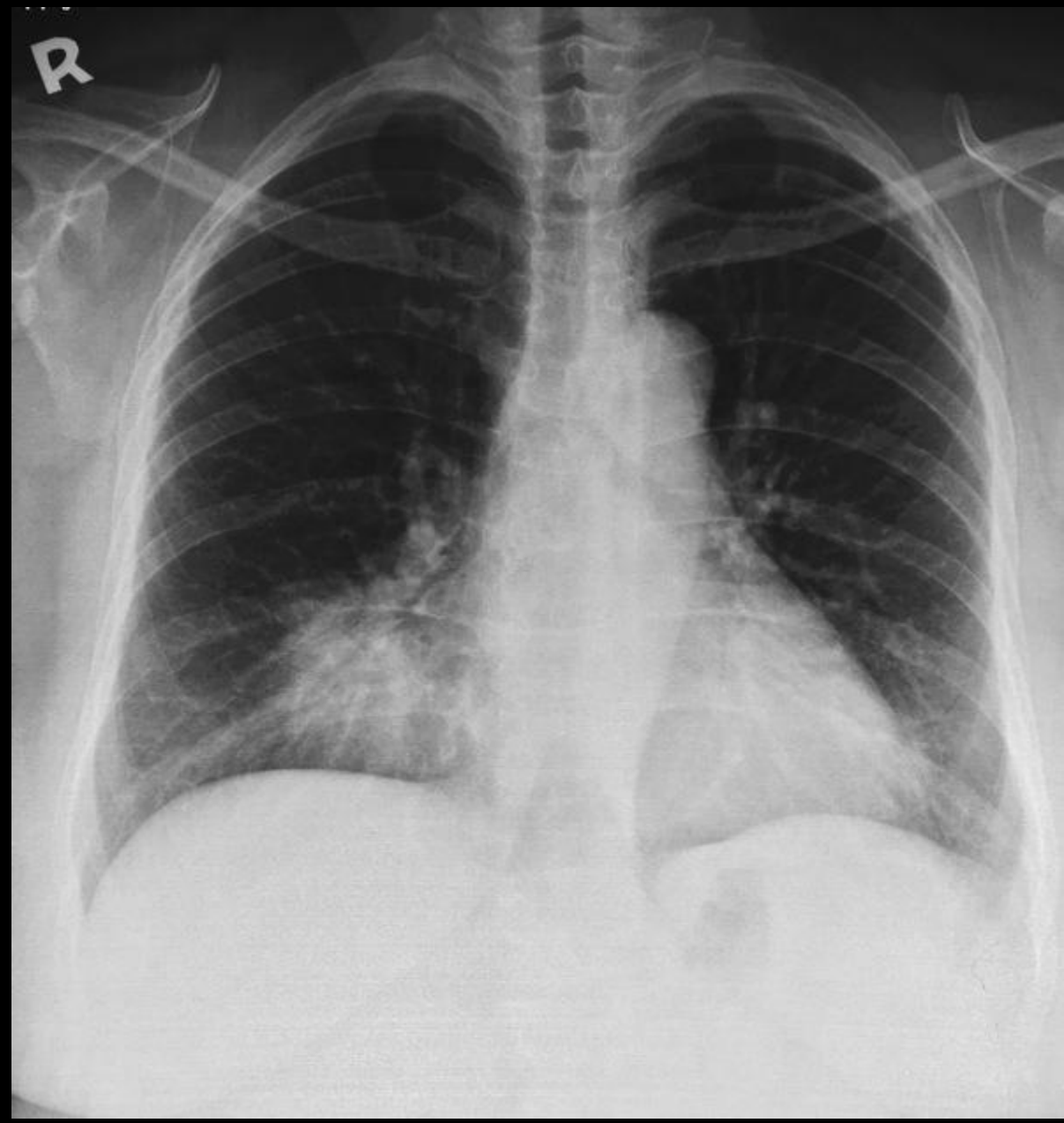

Pleural Effusions







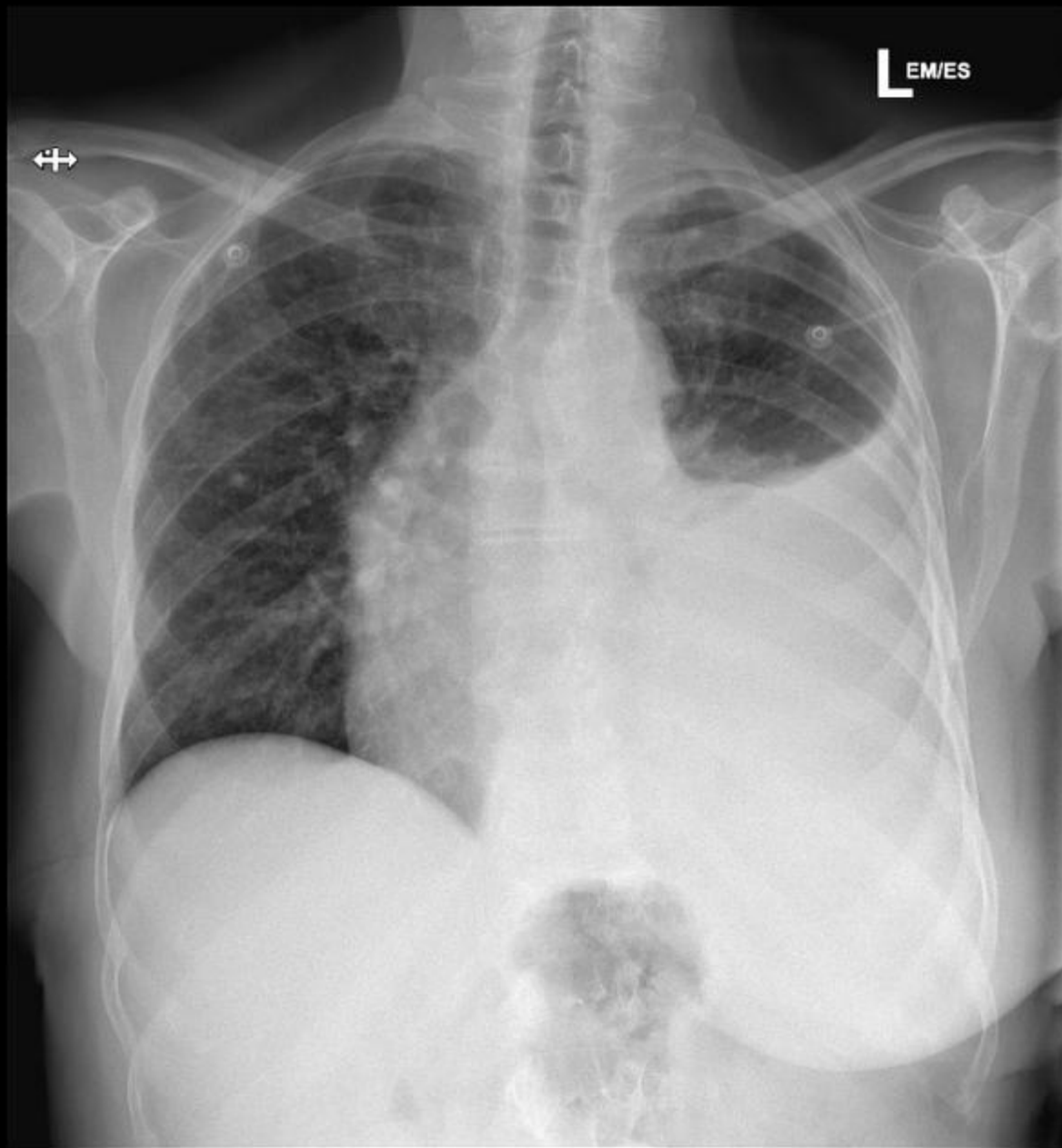

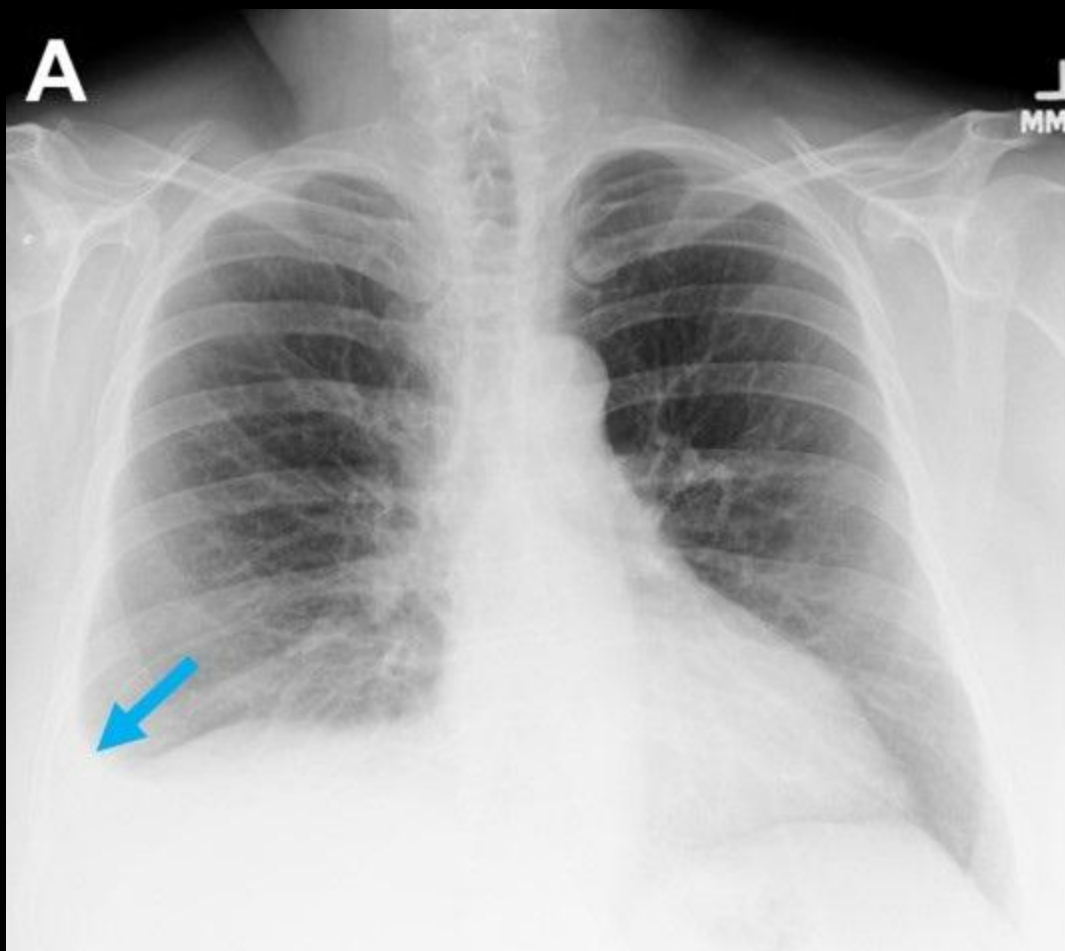

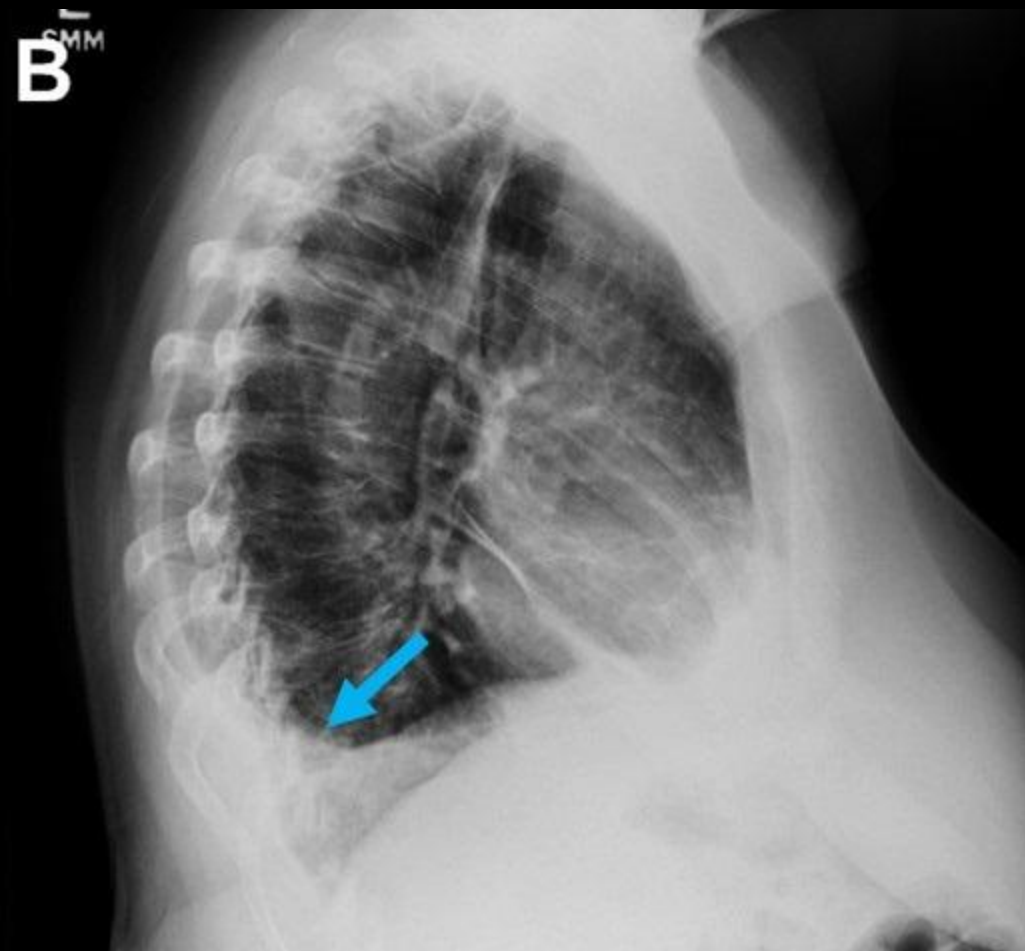

Normal Or Abnormal ?



Systematic Review of CXR:

A
B
C
D
E

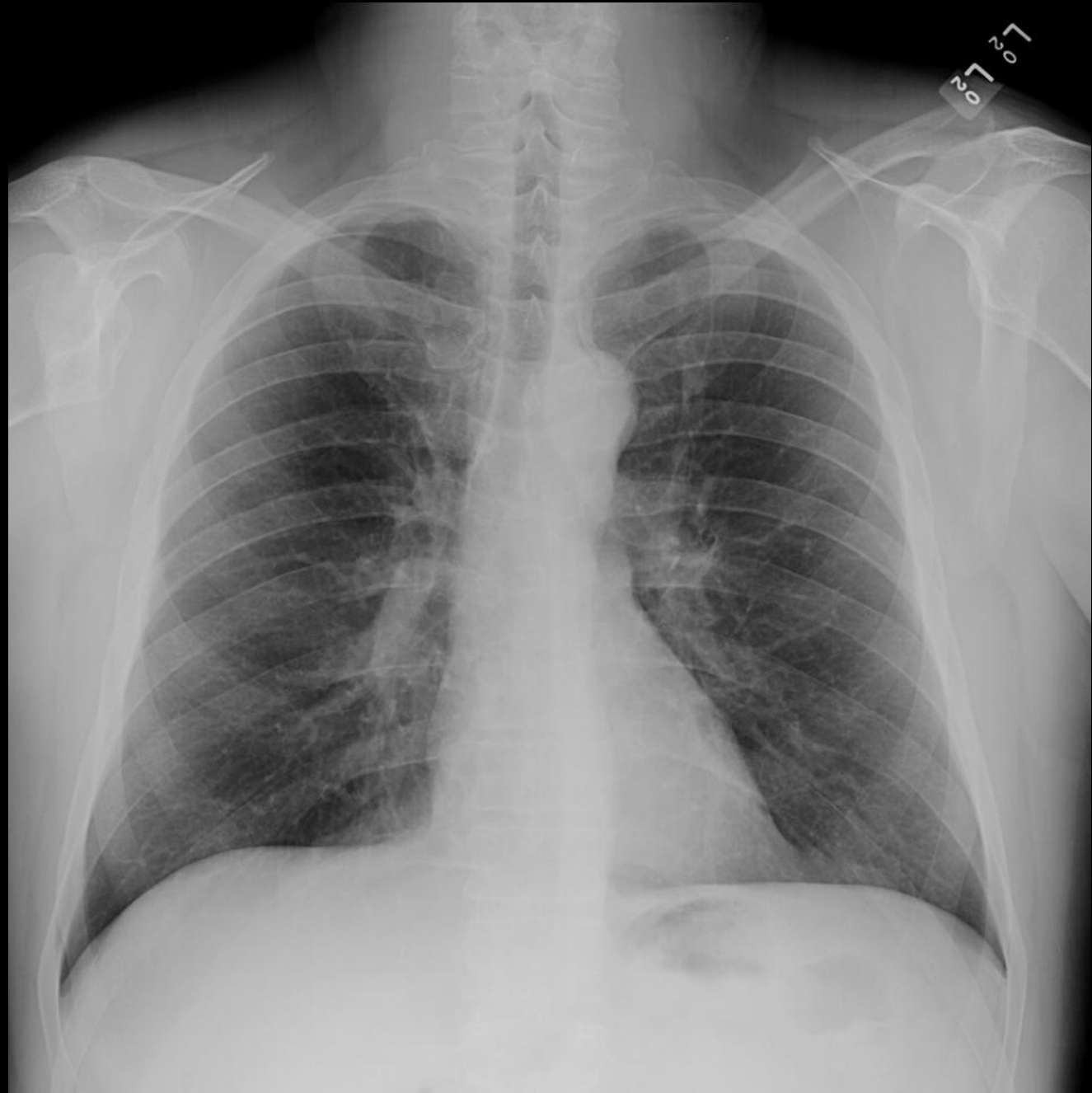

A – Airway

- Smooth
- Straight
- Midline

B – Bones

- Visible
- Smooth

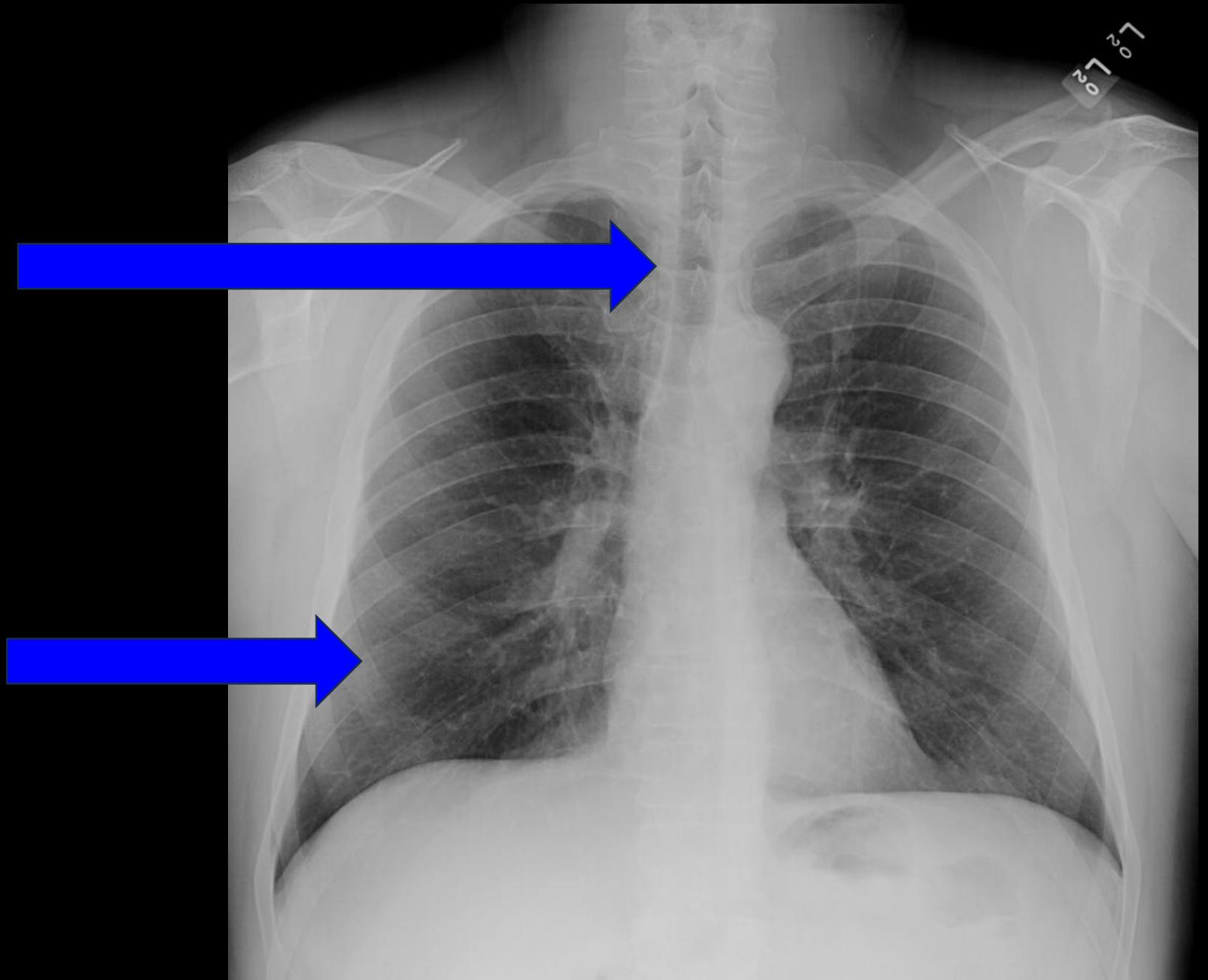

C – Cardiac

- Visible
- Smooth

D – Diaphragm

- Visible
- Smooth
- Sharp angle



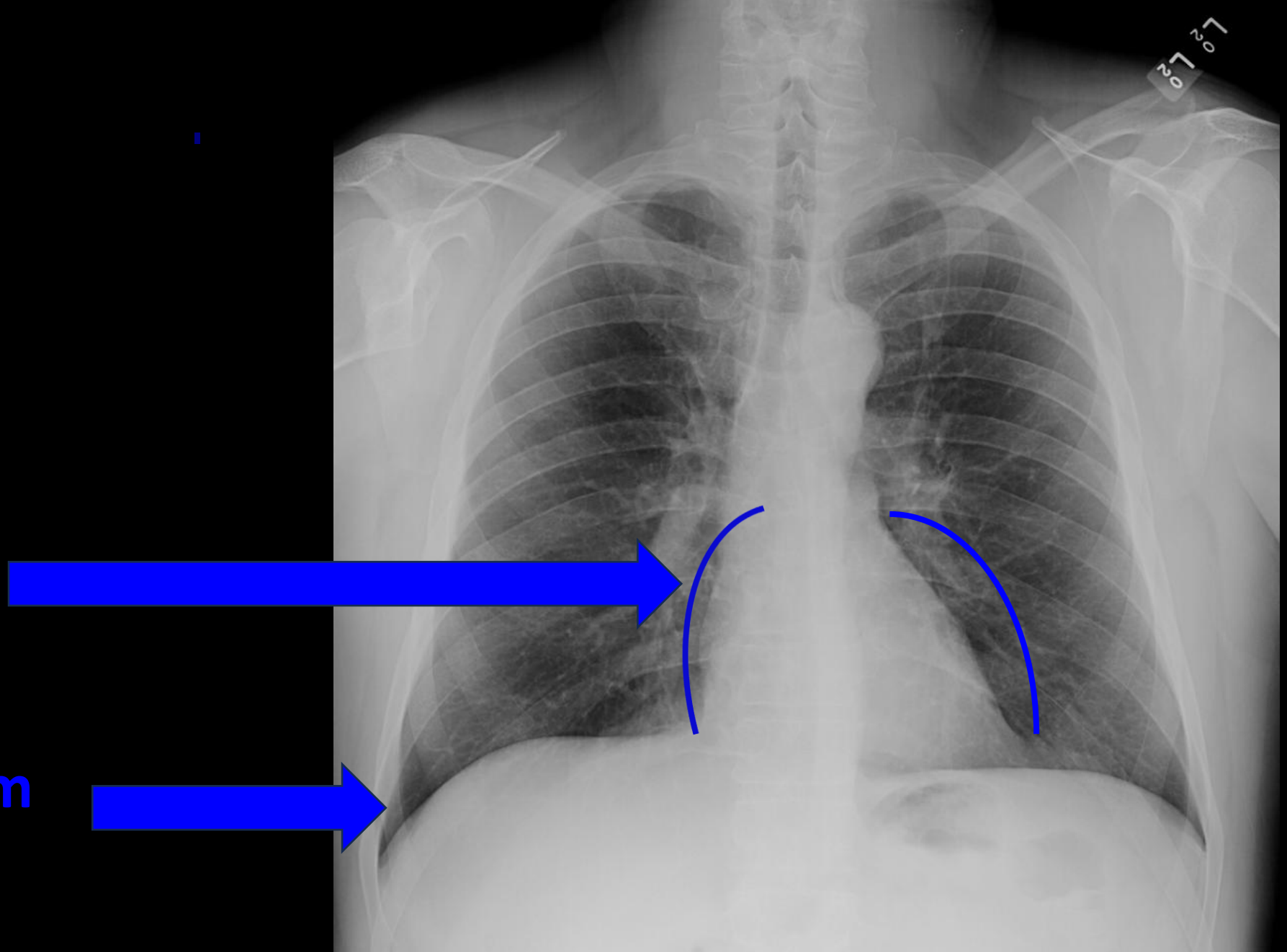

E – Everything Else

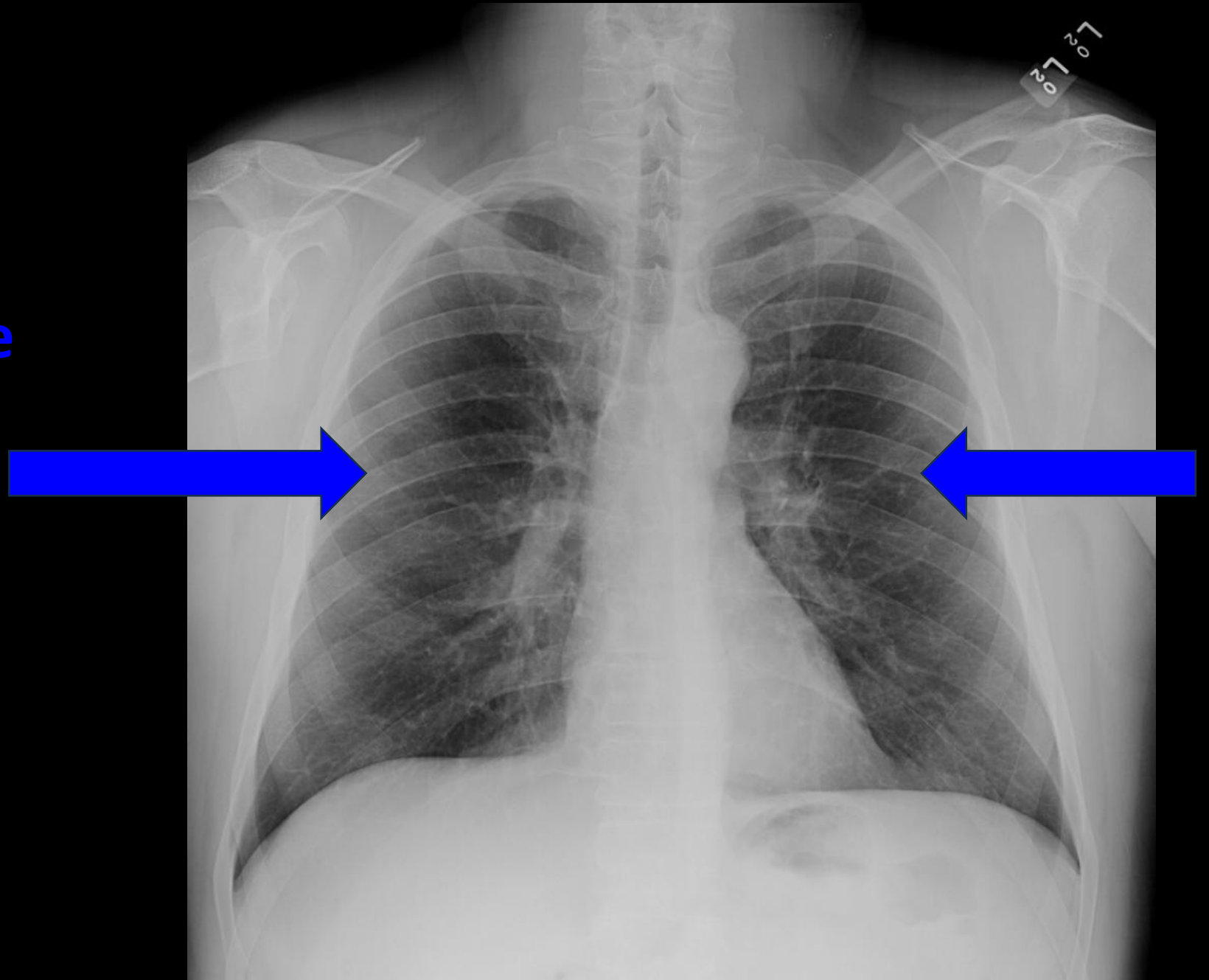

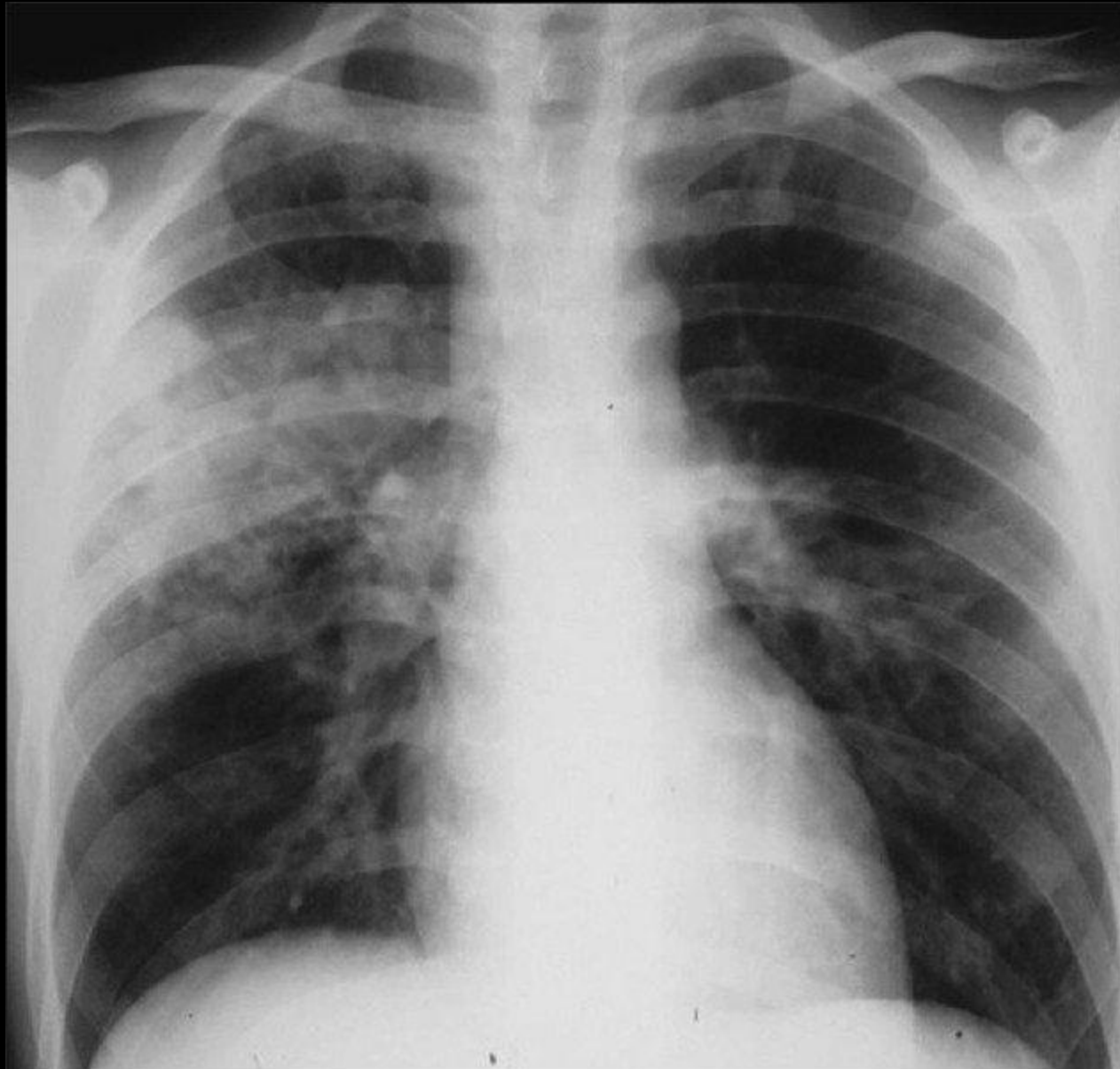

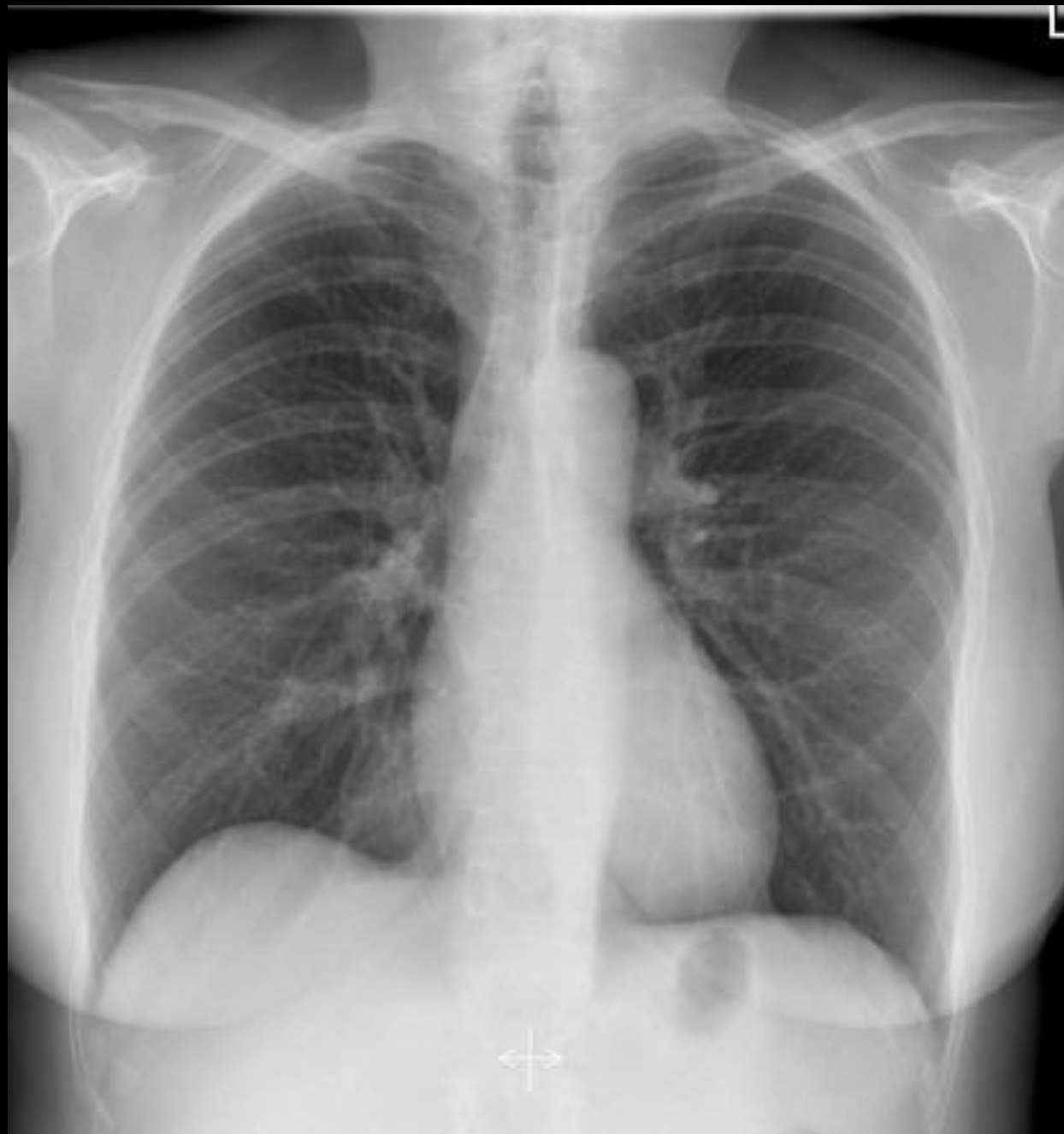

PORTABLE

ERECT

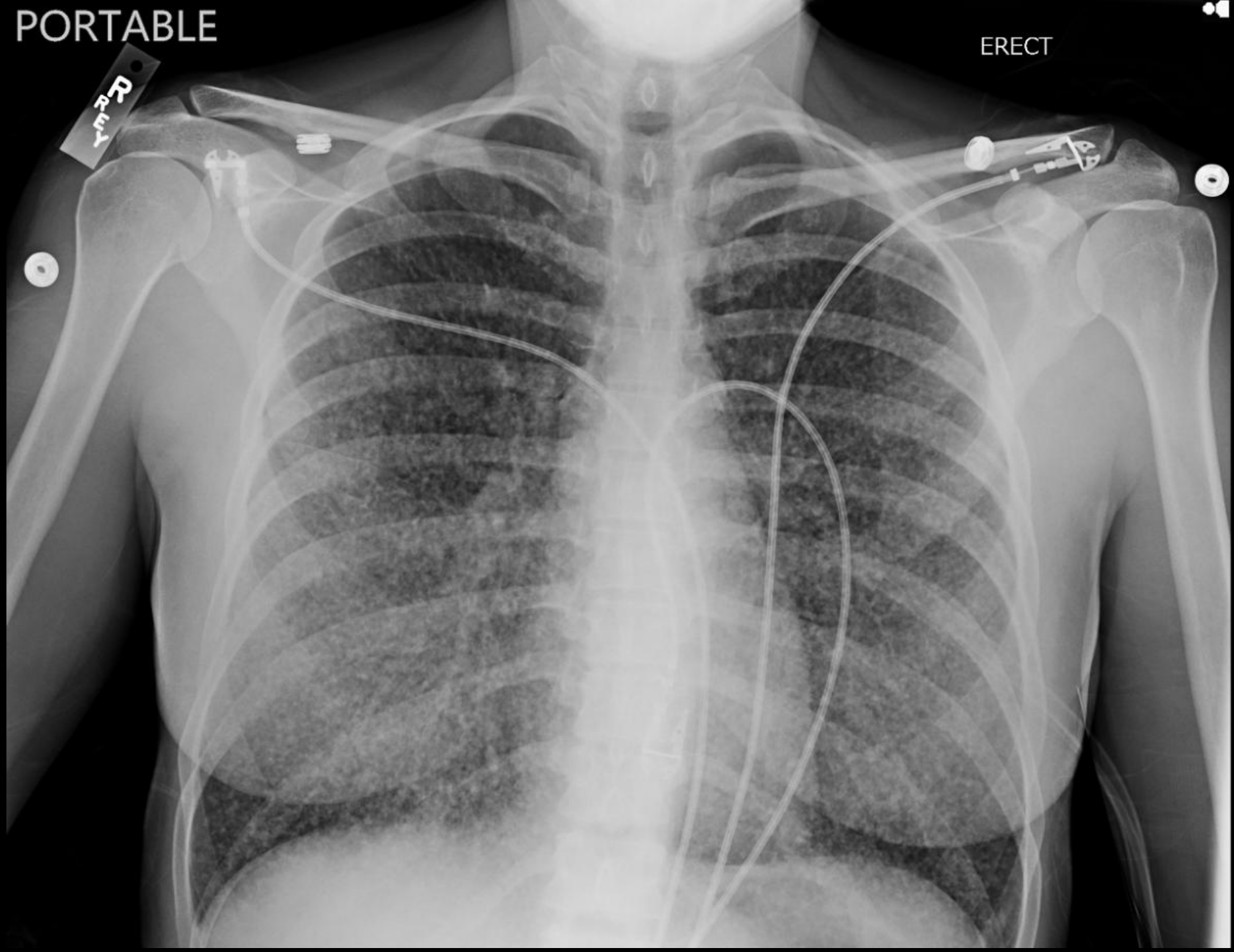

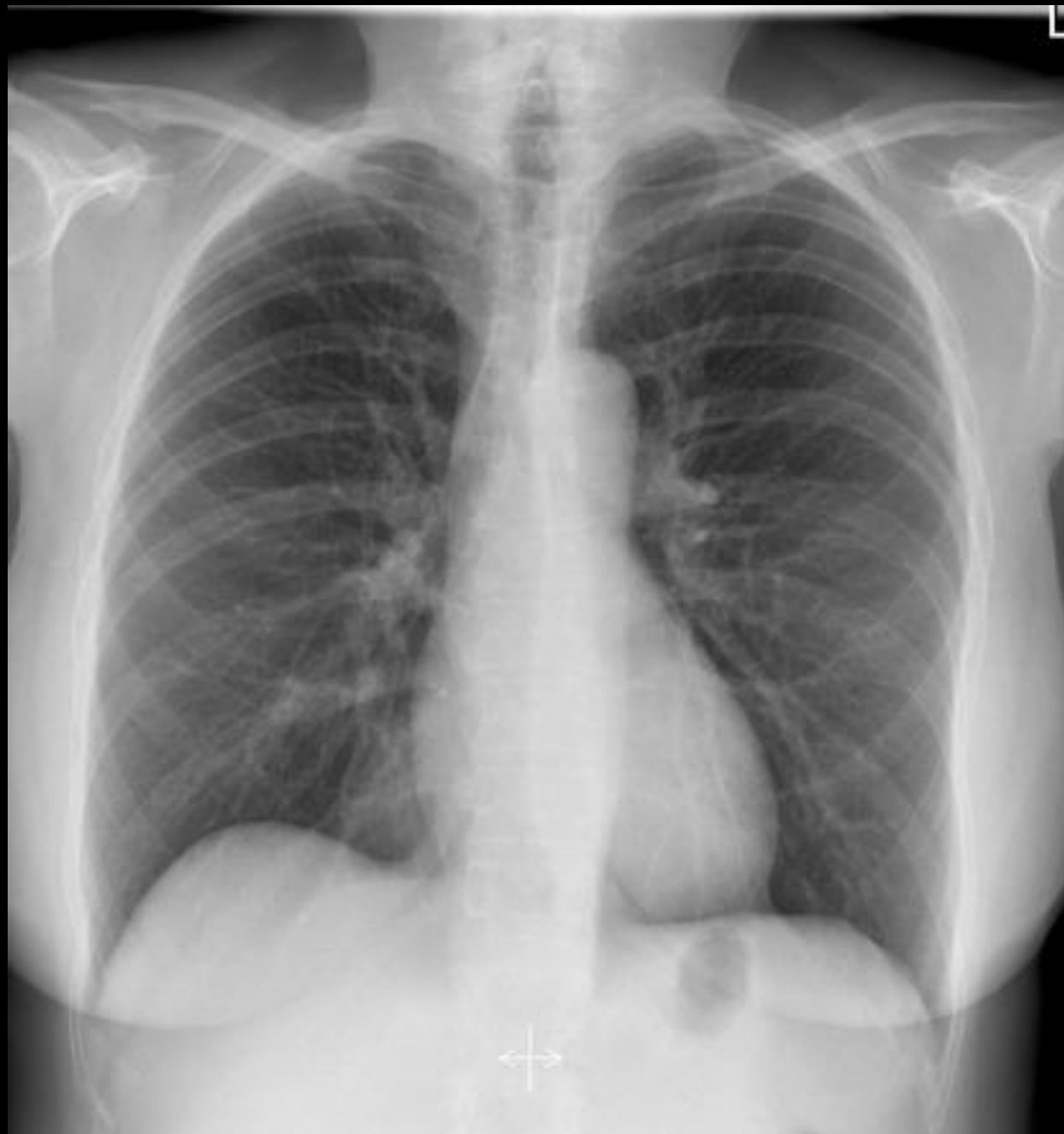

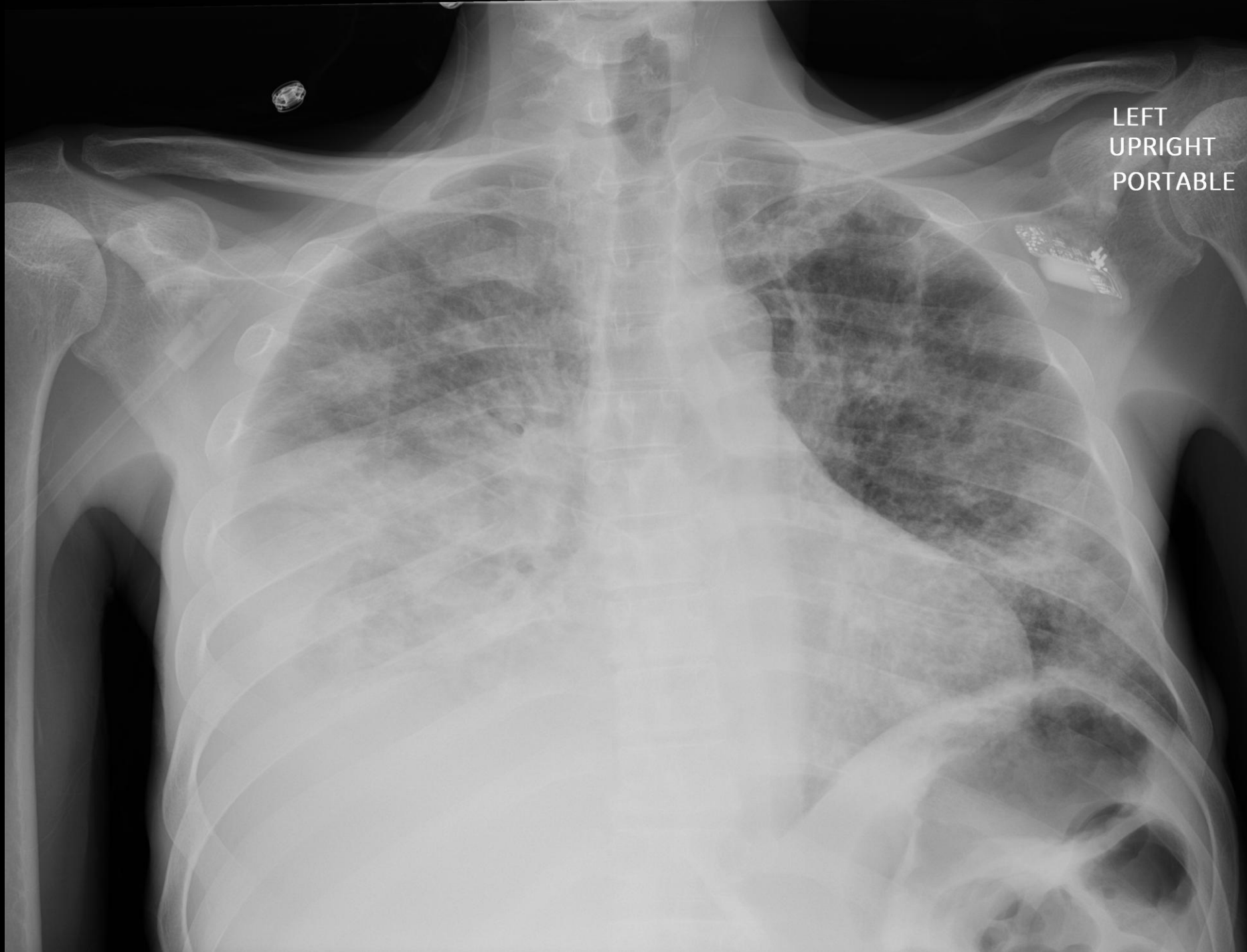

LEFT
UPRIGHT
PORTABLE

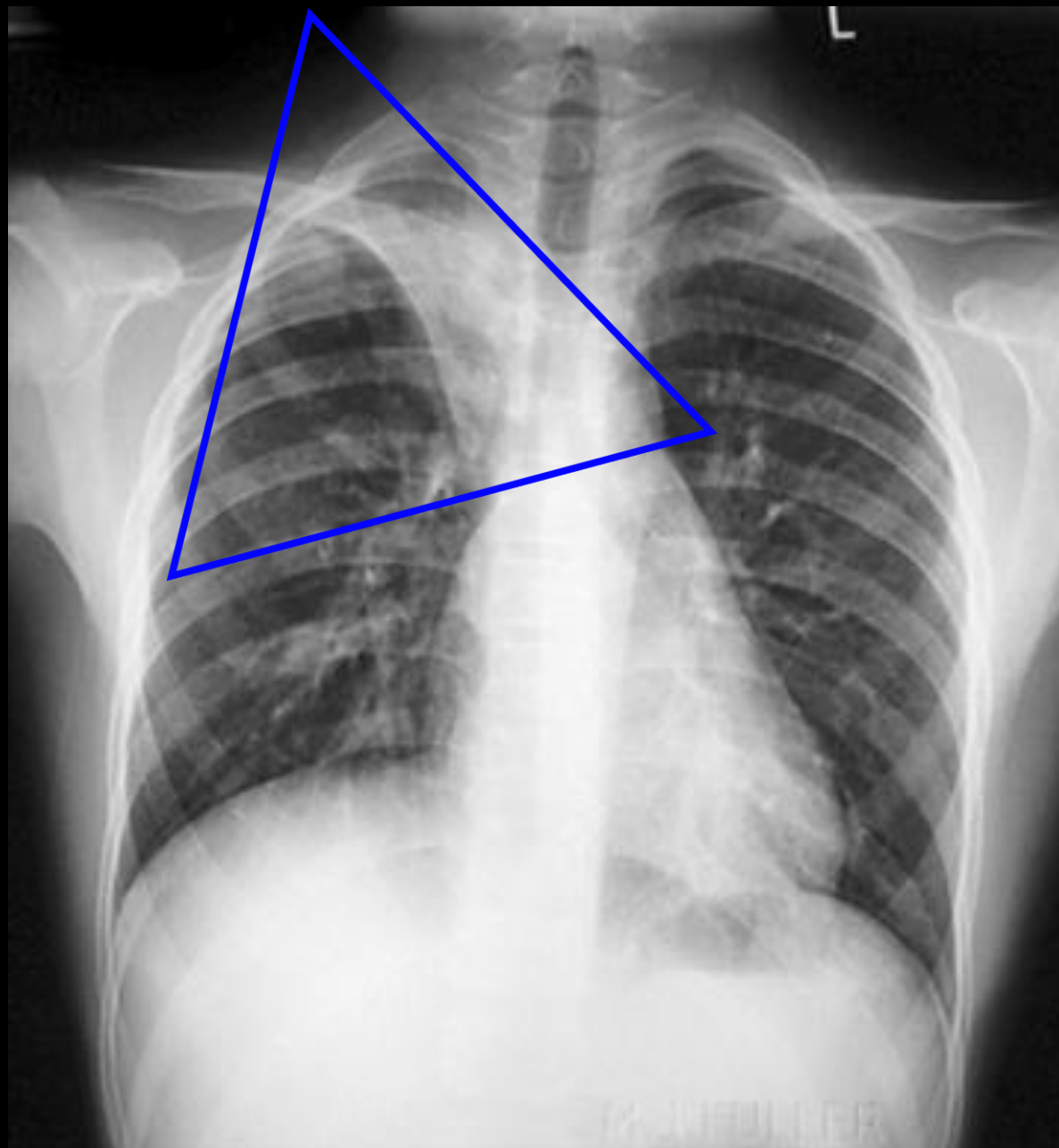

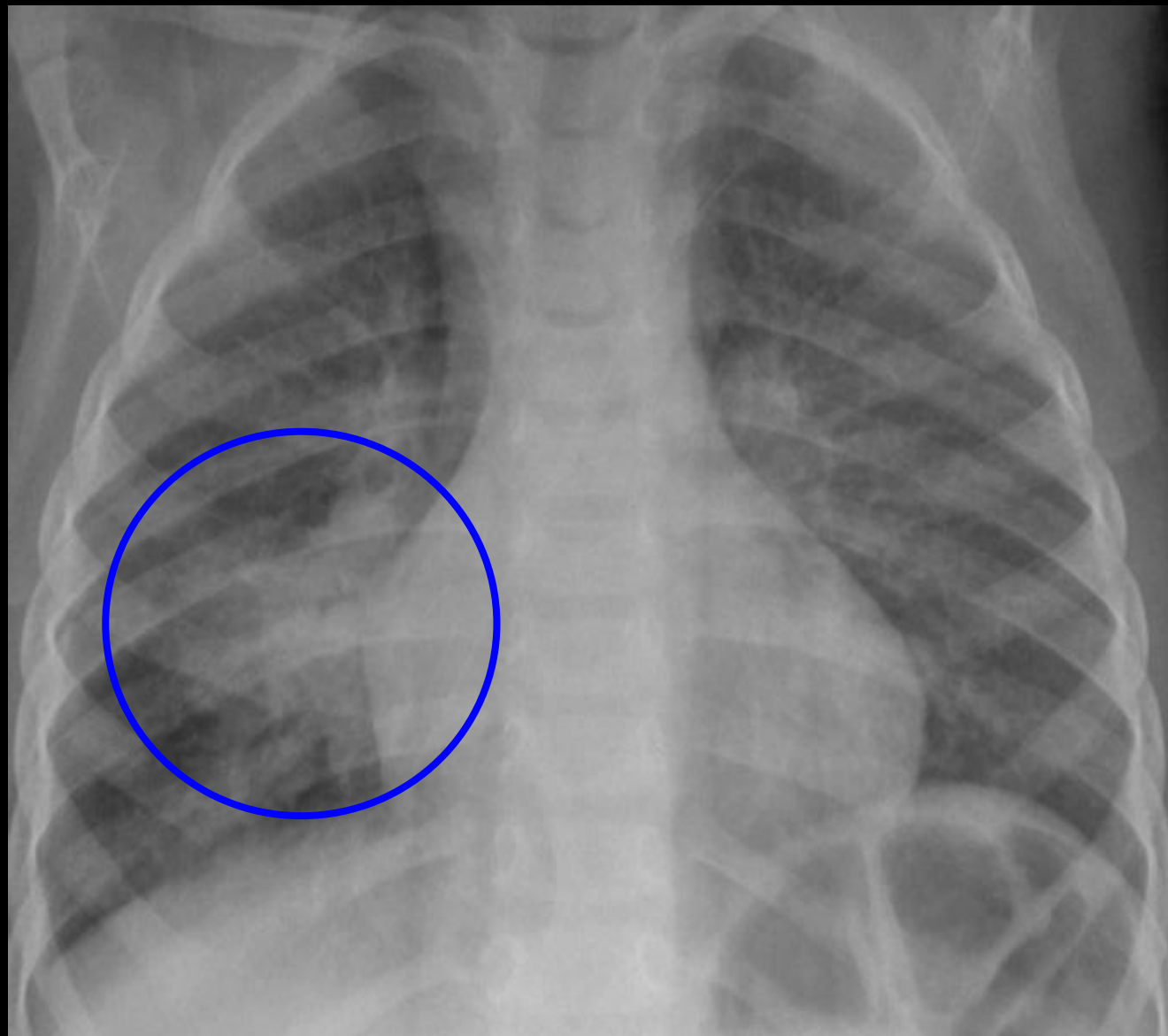

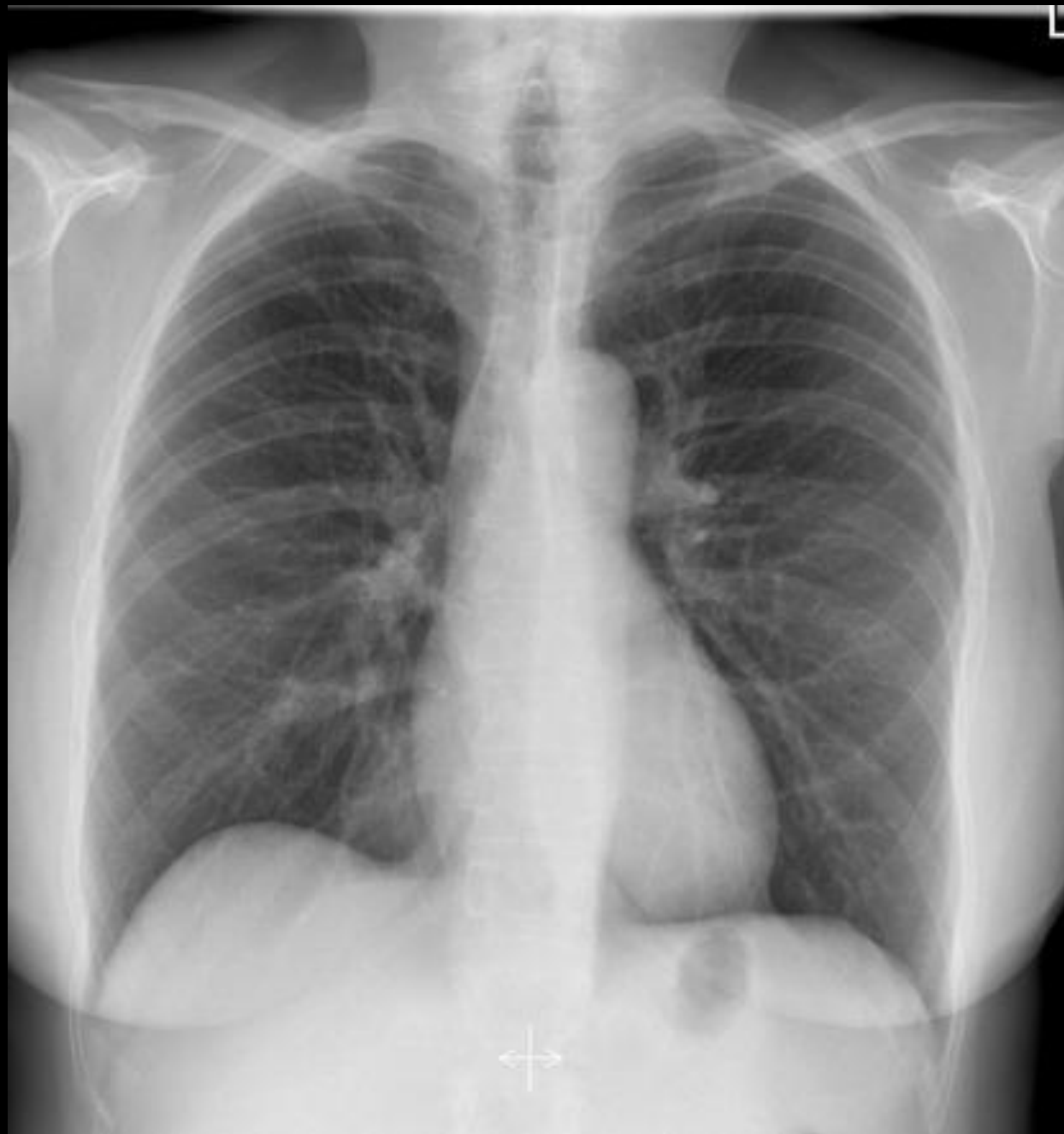

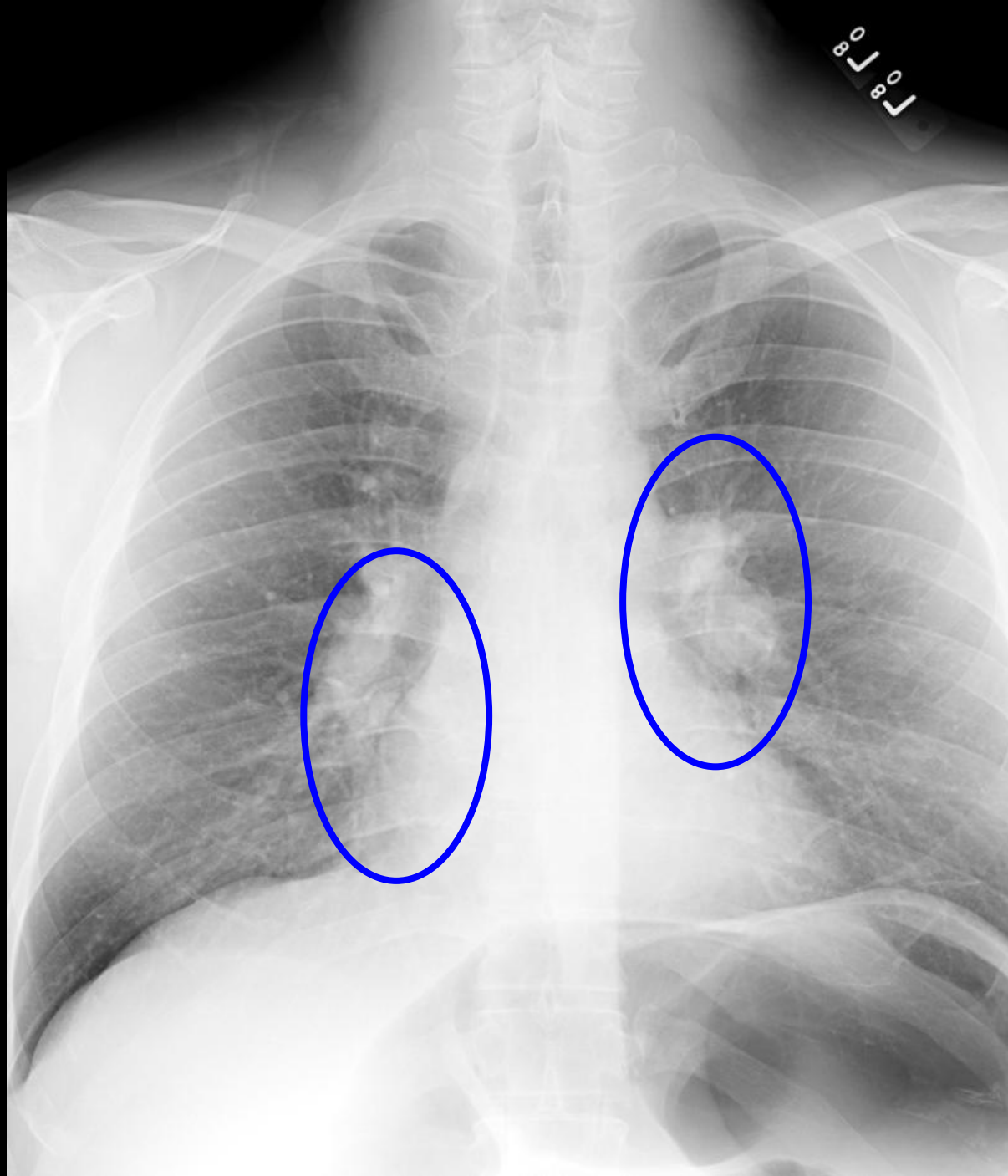

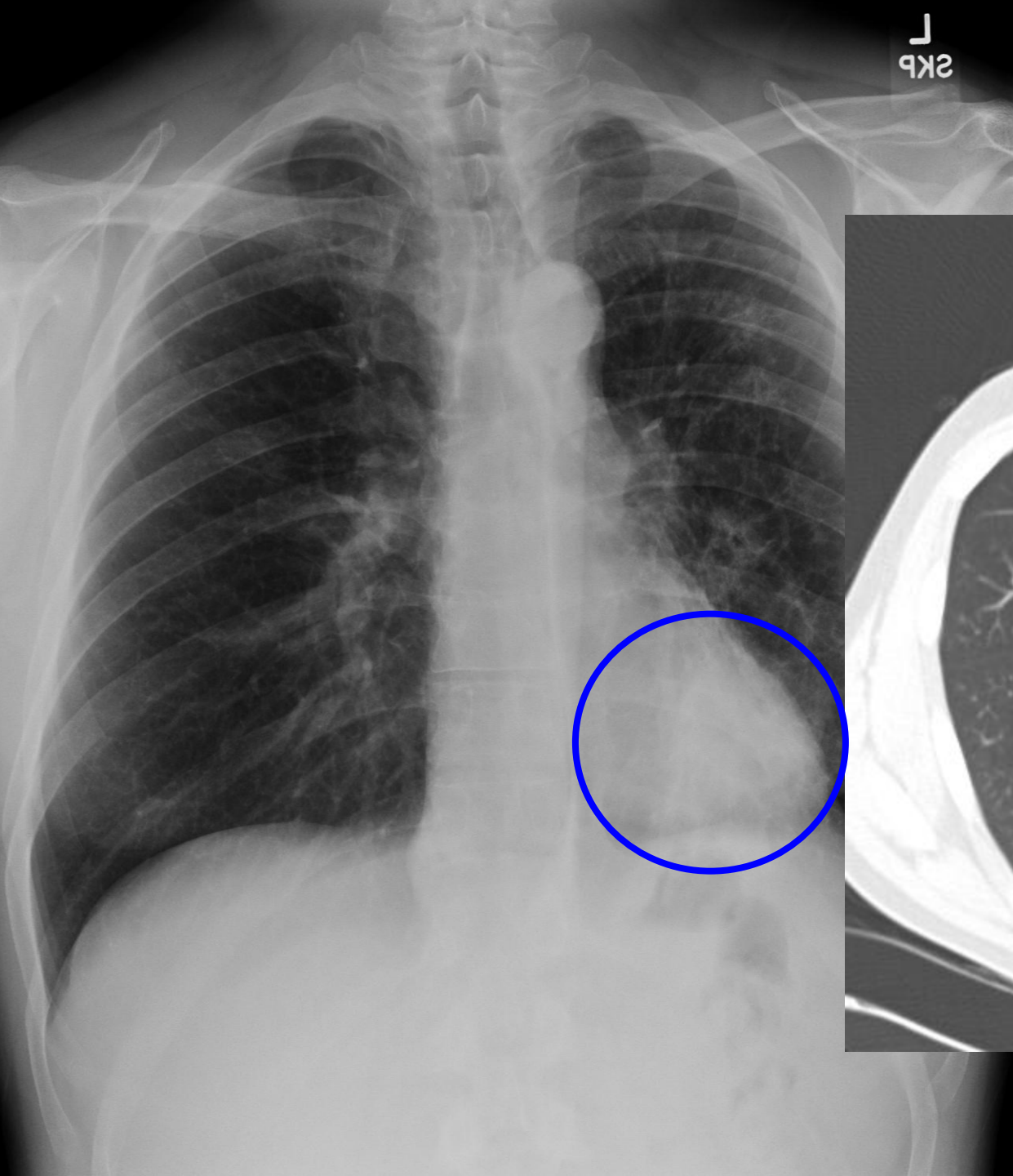

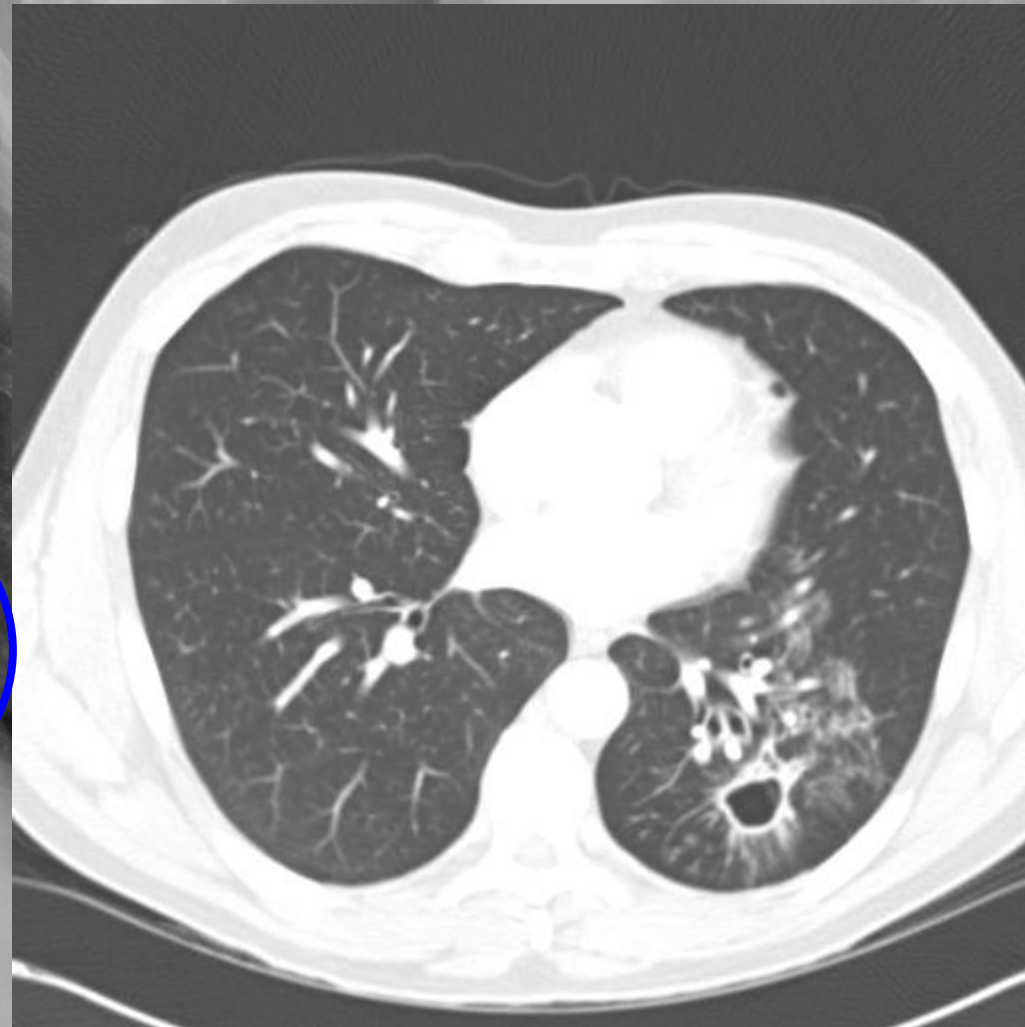

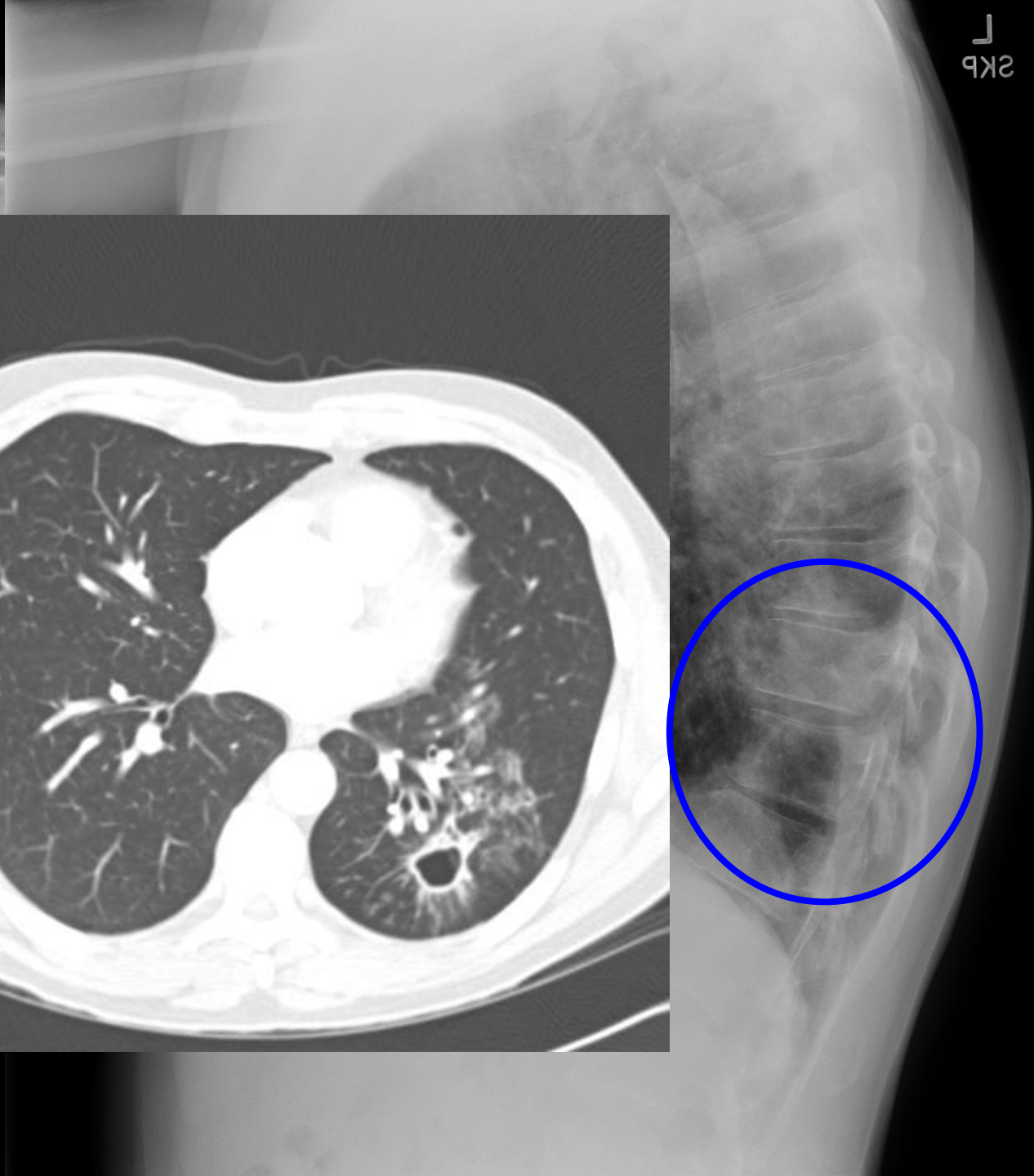

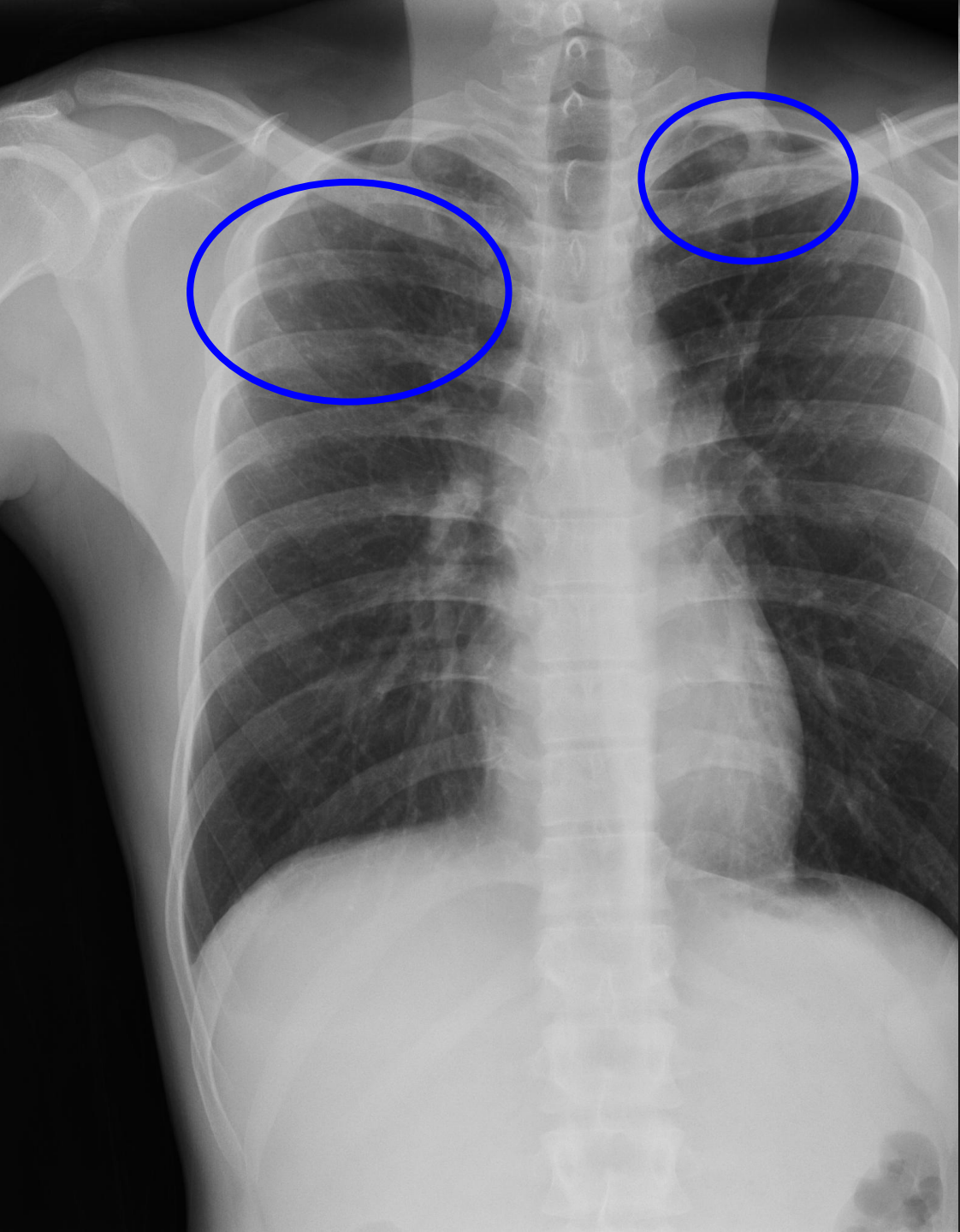

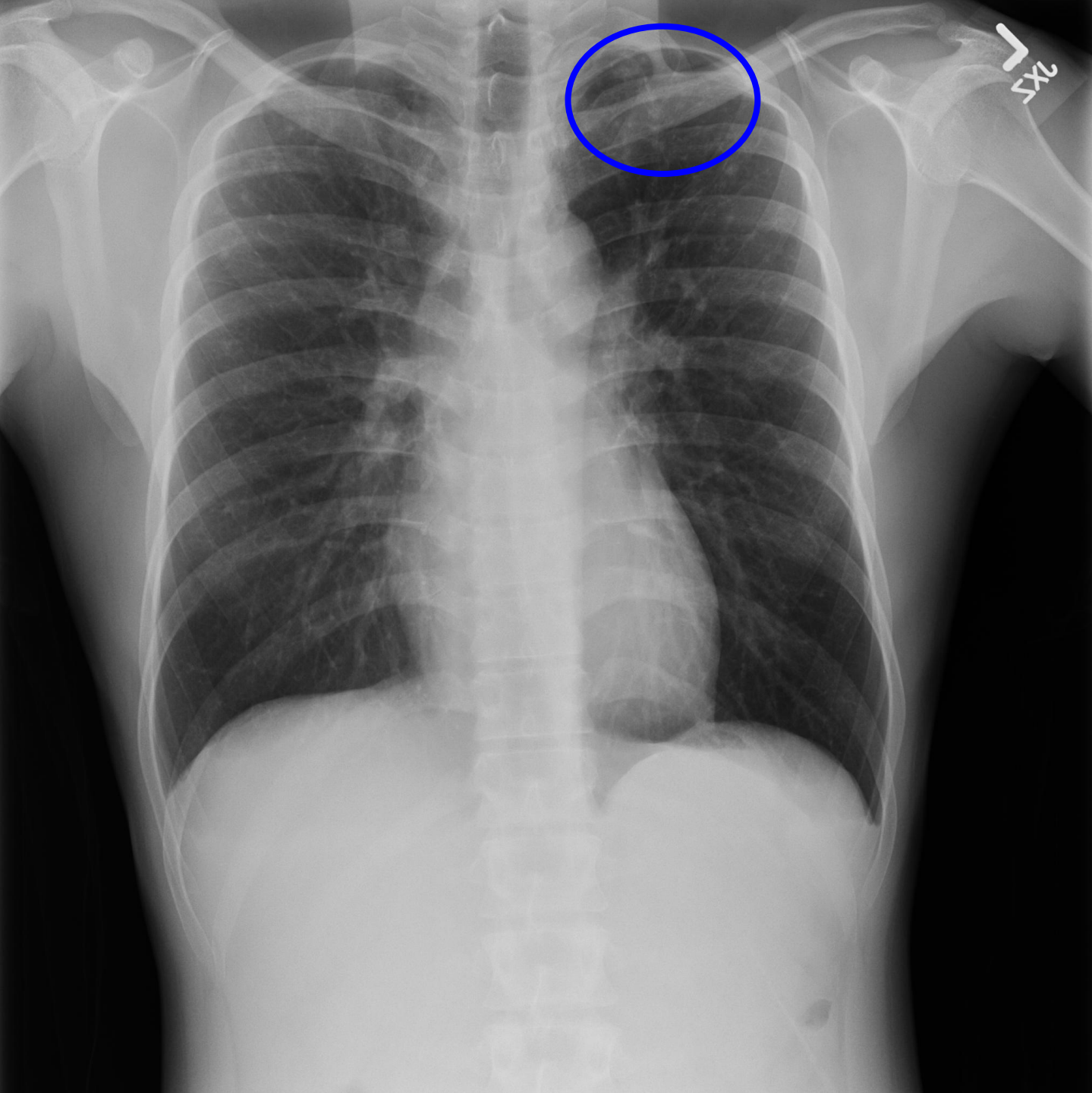

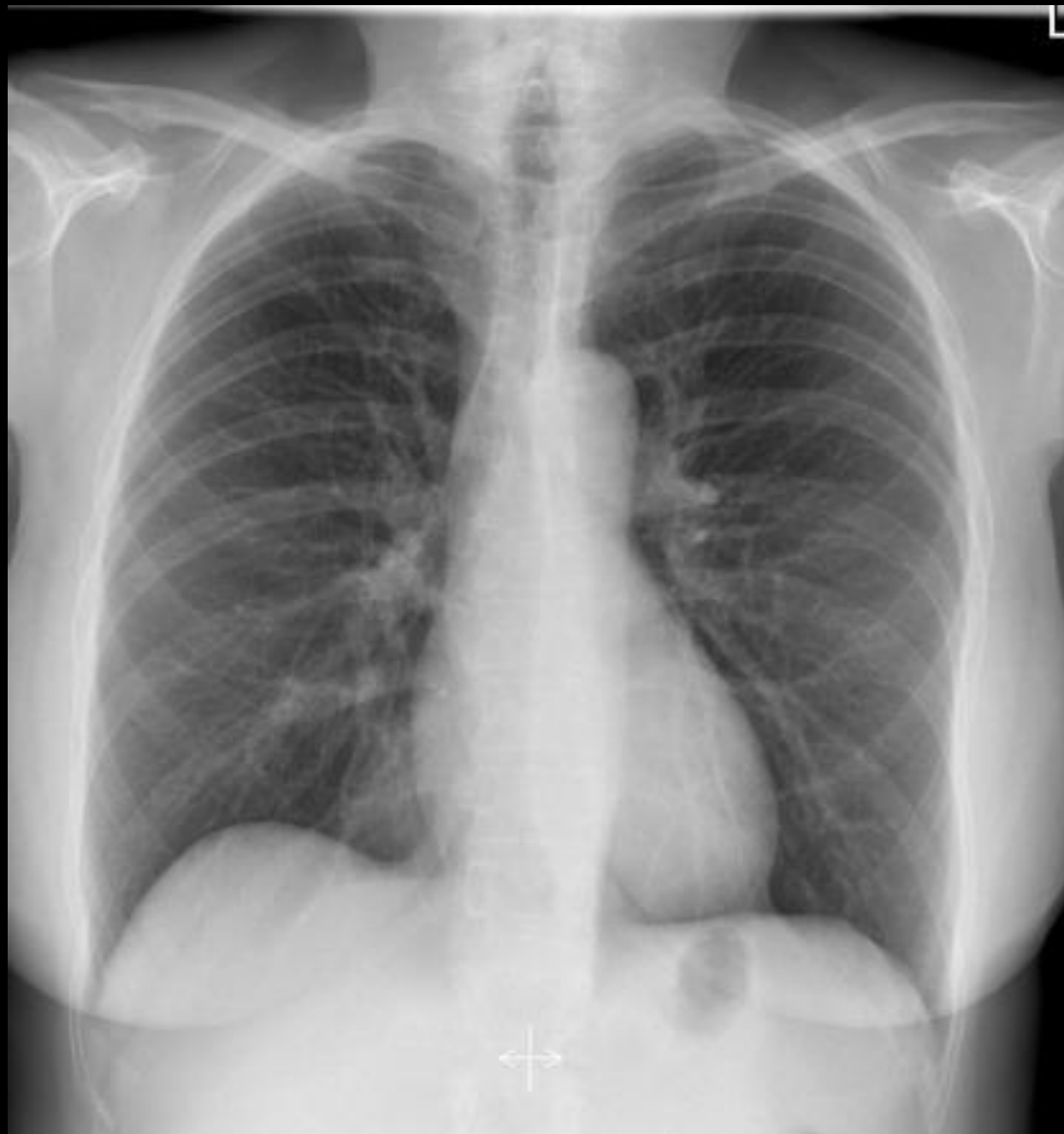

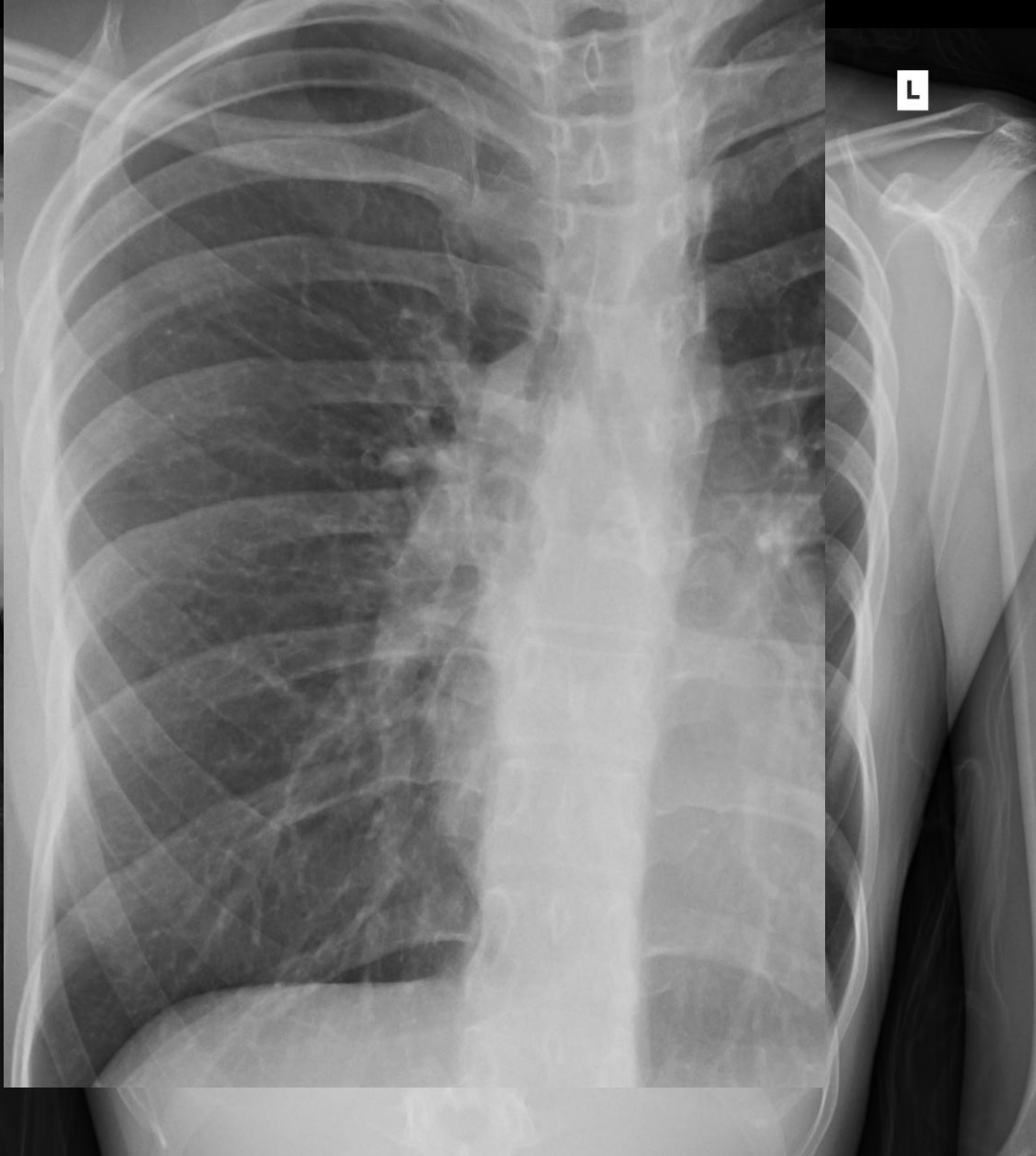

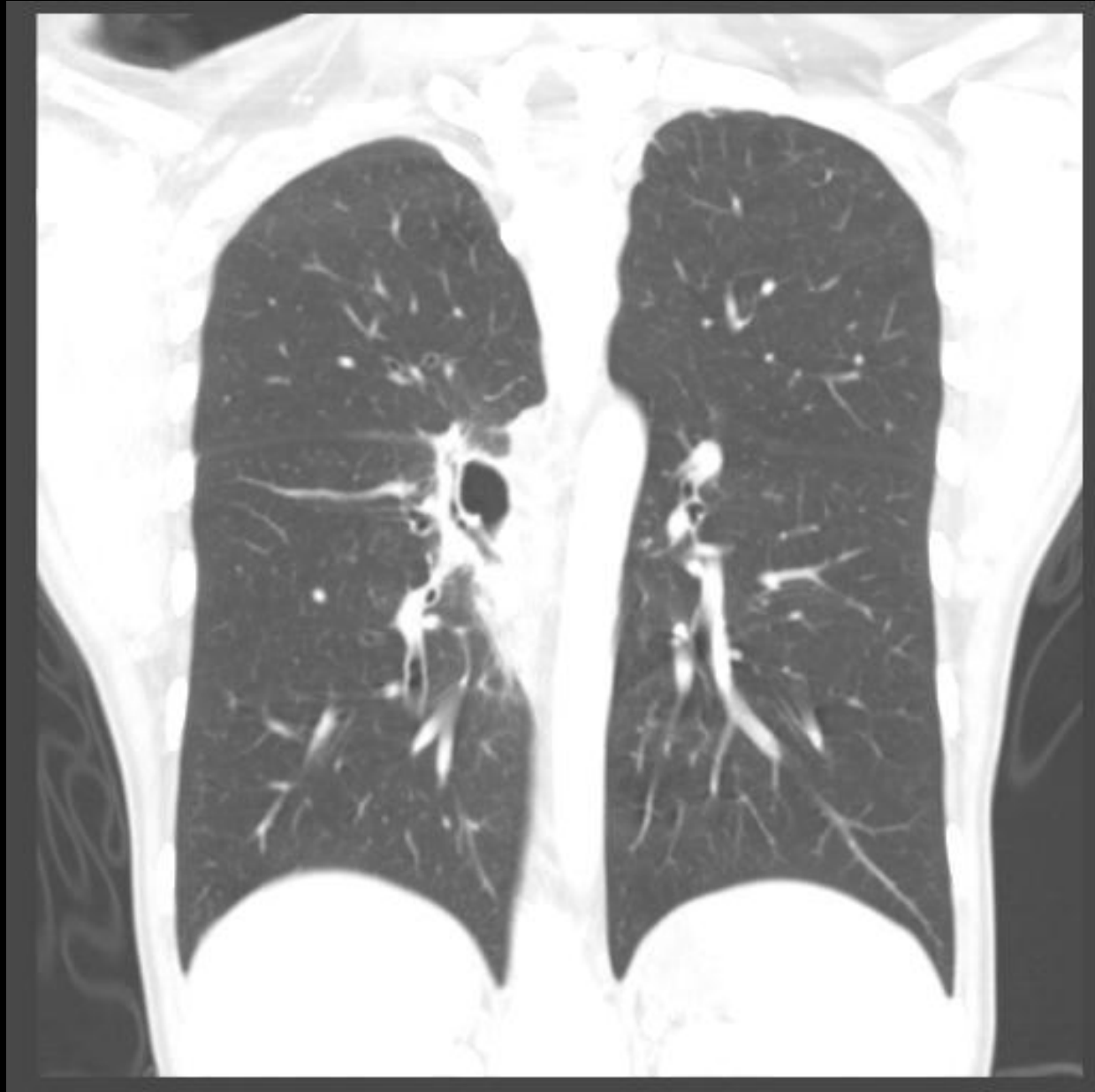

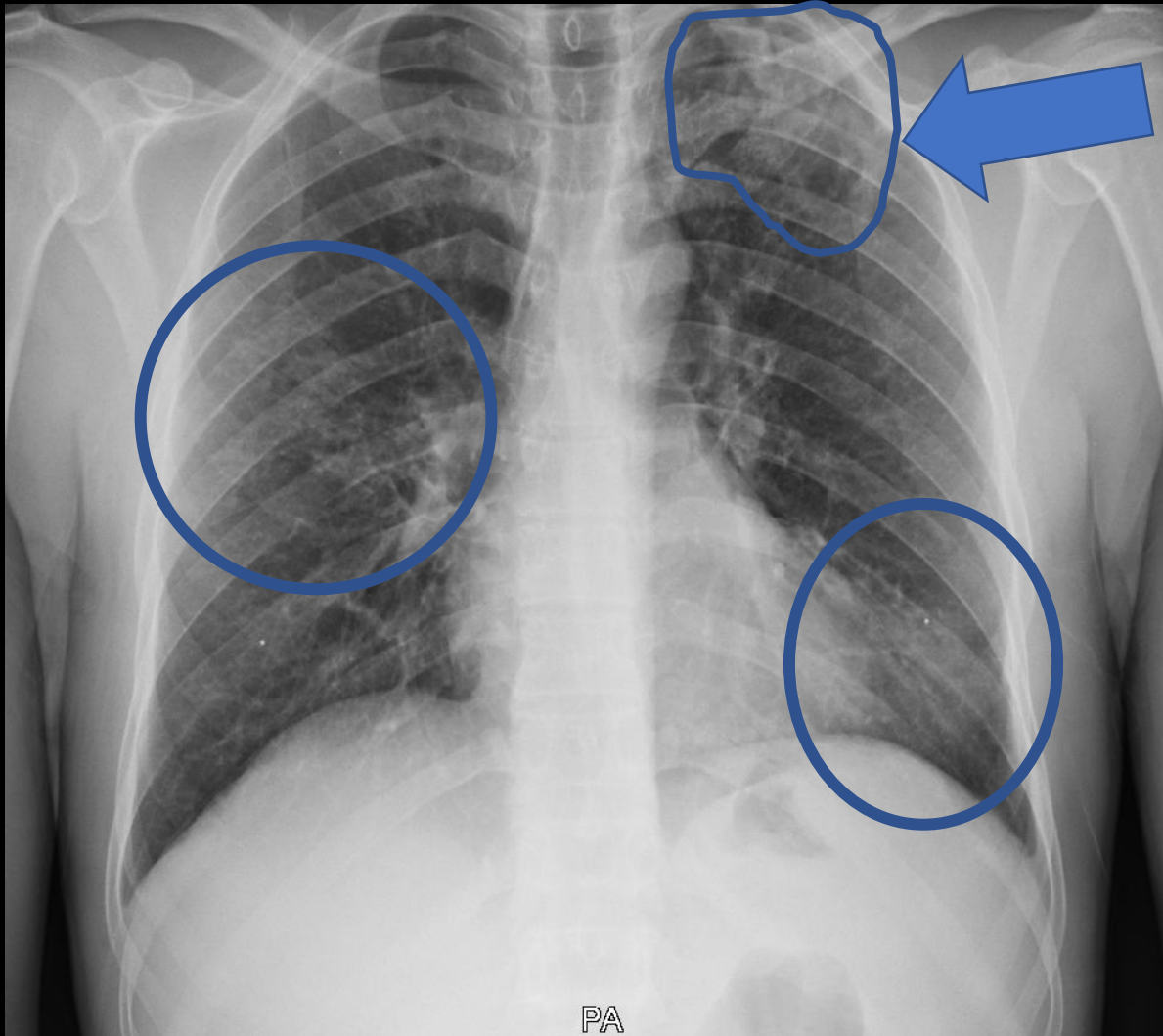

37 year old African man
4 months of cough, weight
loss, and poor energy



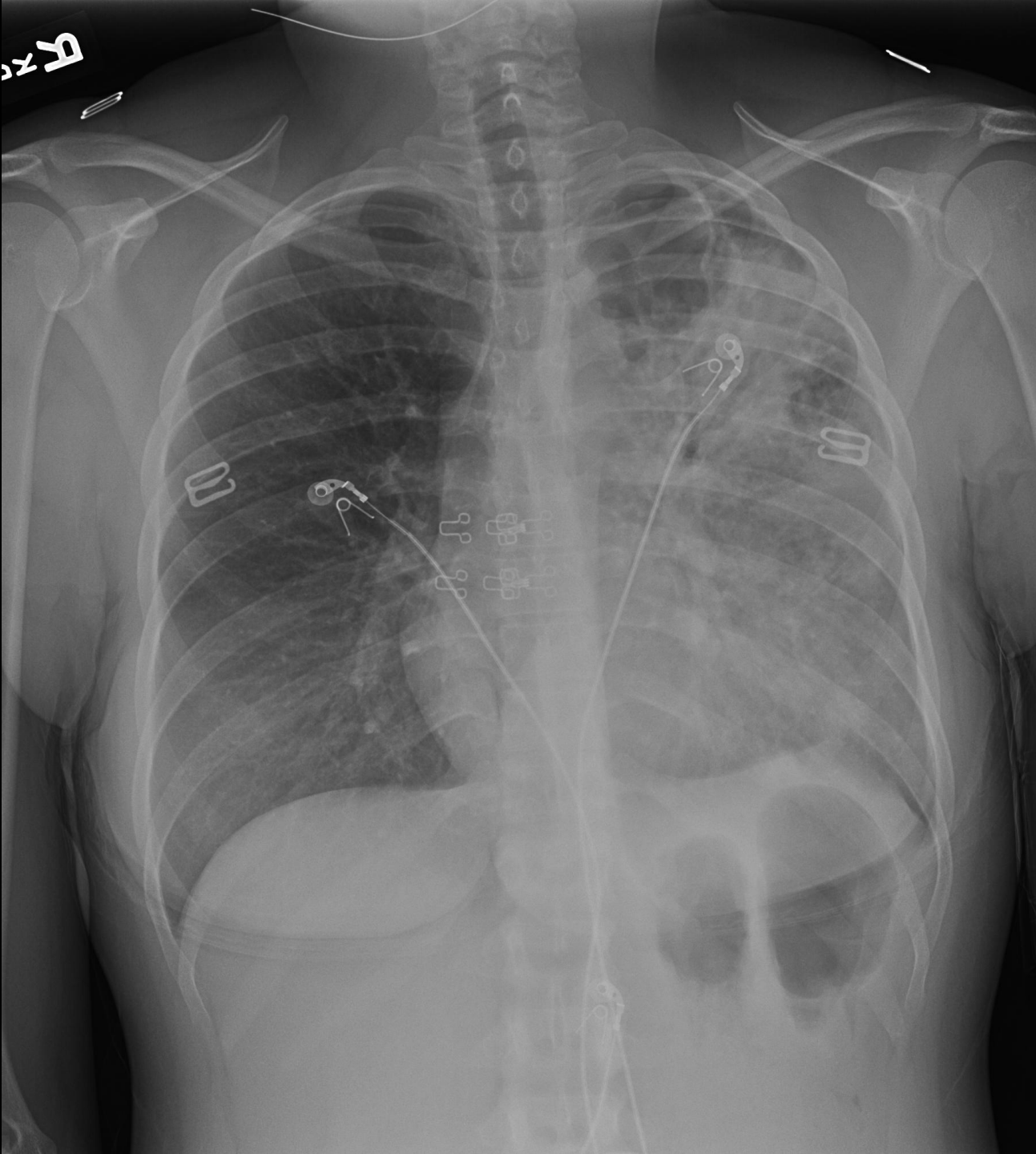

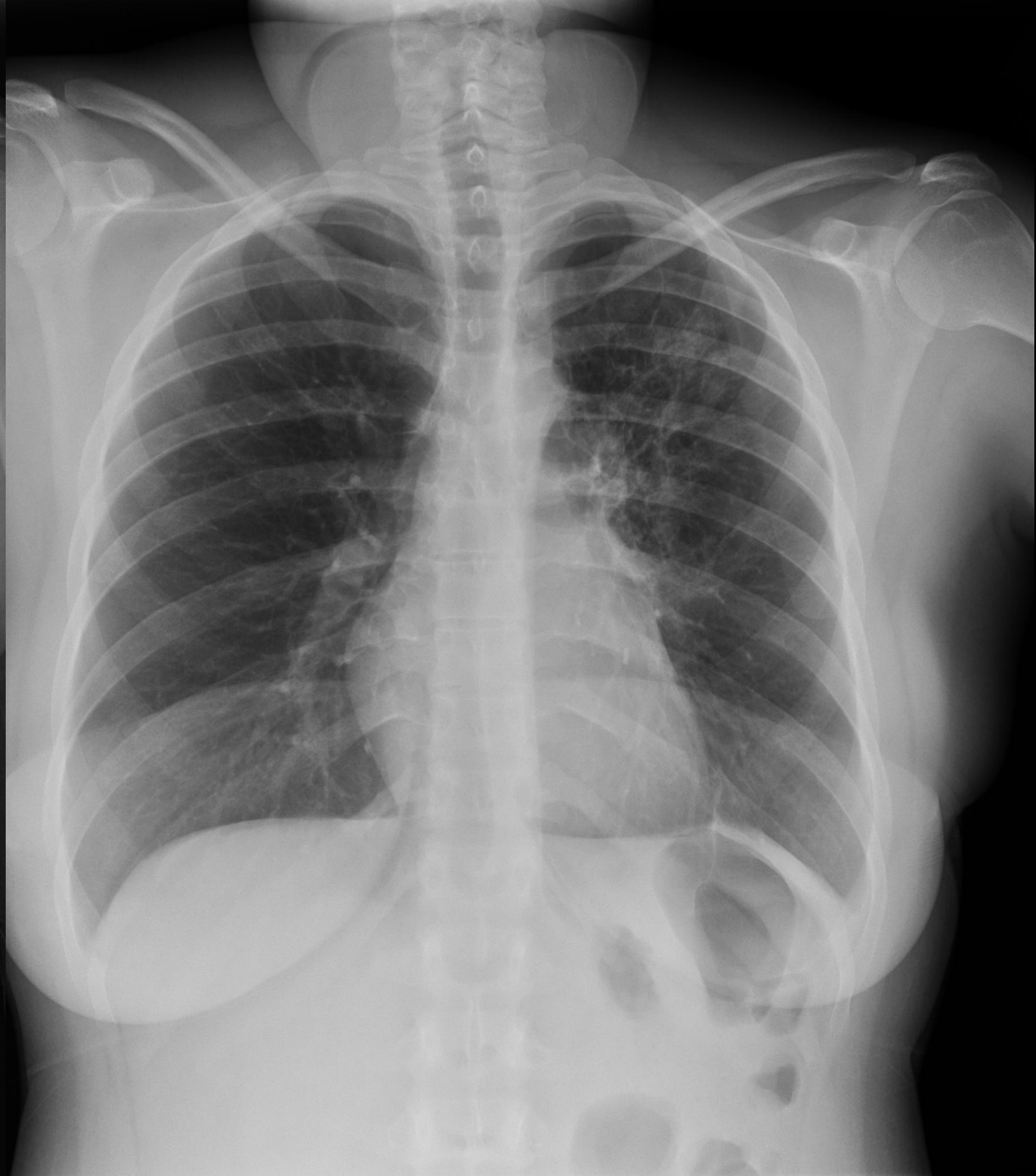

Thank you

Heartland TB Center

